

A circular inset image showing a close-up of a person's mouth with a pair of dental extraction forceps applied to a tooth. The forceps are silver and have a curved, beak-like tip. The person's teeth are white and their lips are pink.

Extracting Forceps



Health Fast Surgical
Surgical Manufacturer Company

www.healthfastsurgical.com

**DENTAL
INSTRUMENTS CATALOGUE**



Health Fast Surgical

Surgical Manufacturer Company

Company Profile

Health Fast Surgical offer a full range of Surgical, Dental and Beauty Instruments specially tailored to the need of our valued client & rsquo;s innovative thinking, professional approach and years of experience has enabled us to put all the sectors of production together like a jigsaw.

For more than three decades, highly skilled and experienced craftsmen engaged to produce and serve quality Surgical, Dental and Beauty Instruments at competitive prices have acquired good reputation across the world enrolling Dlg names of the field as their satisfied associates. Focusing on ultimate leadership and serving humanity. We will create a new concept of market leadership. We are serving humanity with high quality, safe and durable products.

We will enhance this vision by giving exceptional after sales services and support to our clients. We will serve the mankind aiming to upgrade health care services and providing patients and doctors with latest and highest medical services quality.

Factory Unit:

Our factory unit is located in Sialkot which provides easy access to our valuable overseas customers. We are Direct Manufacturer with all the Hi-Tec Manufacturing facilities under one roof which means our products consistently produced to the highest Quality Standards according to customers requirements. We always welcome you to visit our factory.

Product Customisation:

As a direct Manufacturer, we offer a full customisation services to enable you to add any item, your Sponsor Logo/design, Company Logo to your Surgical, Dental and Beauty Instruments and its accessories. We are equipped with latest technology which enables us to Imprint your Logos and design on any place of your Instruments according to your demand.

Customer Care:

Being our customer, you can always be ahead of competition. We reach thousand of our satisfies customers globally to explore our business and discuss their demands. We feel pleasure to meet with our customers worldwide and discuss their demands . We always update our customers from their enquiry to delivery of goods.



ISO
9001:2008





003	Company Profile | Technical Information Firmenprofil | Technische Informationen Profil de l'entreprise | Information technique Perfil de la empresa | Información técnica Profilo Compagnia | Informazioni tecniche	190	Implantology Implantologie Implantologie Implantología Implantologia
004	Extracting Forceps Zahnzangen Daviers Pinzas de extracción Pinze da estrazione	213	Periosteal | Curettes | Rongeurs Raspatorien | Küretten | Hohlmeißelzangen Rugines | Curettes | Pincas gouges Periostótomos | Curetas | Pinzas gubias 221 Scollaperiosteo | Curettes | Pinze ossivore
043	Root Elevators Wurzelheber Elevatori per radici Elevadores para raíces Elévateurs pour racines	238	Dental Restoration | Periodontology Restaurative Zahnheilkunde | Parodontologie Odontologie conservatrice | Parodontie Odontología conservadora | Periodoncia Odontoiatria conservativa | Parodontologia
074	Scalpel Blades and Handles Skalpellschneidmesser und Skalpellschneidgriffe Lames et manches de bistouris Hojas y mangos de bisturí Lame e manici per bisturi	303	Suction Tubes Saugkanülen Canules d'aspiration Cánulas de aspiración 313 Cannule per aspirazione
081	Surgical Scissors Chirurgische Scheren Ciseaux chirurgicaux Tijeras quirúrgicas Forbici Chirurgiche	310	Orthodontics Kieferorthopädie Orthodontie Ortodoncia 321 Ortodonzia
109	Tissue and Dressing Forceps Chirurgische und Anatomische Pinzetten Pincas à tissu et à pansement Pinzas quirúrgicas y anatómicas Pinzette chirurgiche e anatomiche	320	Crown Instruments | Laboratory Kroneninstrumente | Labor Instruments à couronnes | laboratoire Instrumentos para coronas | laboratorio 333 Strumenti per corone | laboratorio
136	Needle Holders Nadelhalter Porte-aiguilles Porta-agujas Port'aghi	333	Instrument Maintenance | Sterilization Instrumentenwartung | Sterilisierung Entretien des instruments | Stérilisation Mantenimiento | Esterilización 347 Manutenzione | Sterilizzazione
158	Hemostatic Forceps | Towel Clamps Arterienklemmen | Tuchklemmen Pincas hémostatiques | Fixe-compresses Pinzas hemostáticas | Pinzas de campo Pinzette emostatiche | Fissateli		
169	Retractors | Mouth Gags Retraktoren | Mundsperrerr Écarteurs | Ouvre-bouche Separadores | Abre bocas Divaricatori | Aprobocca		



ISO
9001:2008





Health Fast Surgical

Surgical Manufacturer Company



ISO
9001:2008



www.healthfastsurgical.com

Zahnzangen, Englische Form
Extracting Forceps, English Pattern
Pinze per estrazione, Forma Inglese
Pinzas da extracción, Forma Inglesa
Daviers, Forme Anglaise

DI-1
Fig. 1

Obere Schneide- und Eckzähne
Upper Incisors and cuspids
Incisivi e canini superiori
Incisivos y caninos superiores
Incisives et canines supérieures



1/1

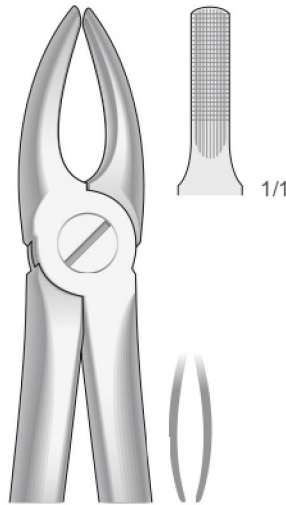

DI-2
Fig. 2

Obere Schneide- und Eckzähne
Upper Incisors and cuspids
Incisivi e canini superiori
Incisivos y caninos superiores
Incisives et canines supérieures

1/1

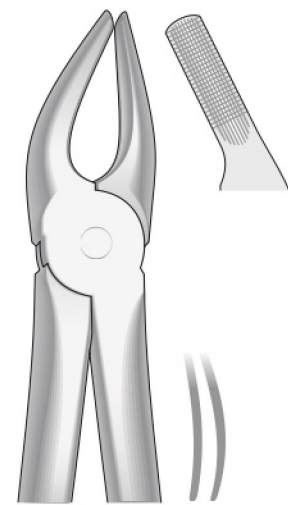

DI-7
Fig. 7

Obere Prämolaren
Upper premolars
Premolari superiori
Premolares superiores
Prémolaires supérieures

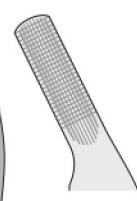

1/1

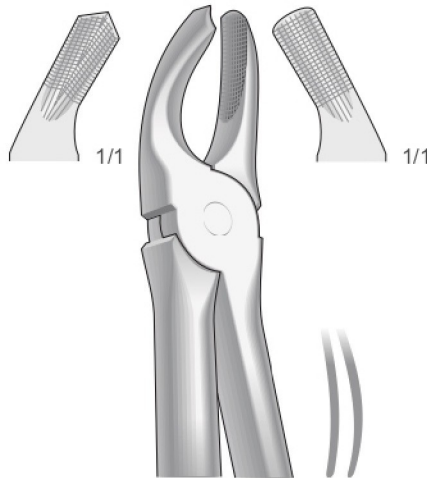

DI-17
Fig. 17

Obere Molaren, rechts
Upper molars, right
Molari superiori, destra
Molares superiores, derechos
Molaires supérieures, droites



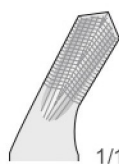

1/1

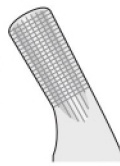

1/1



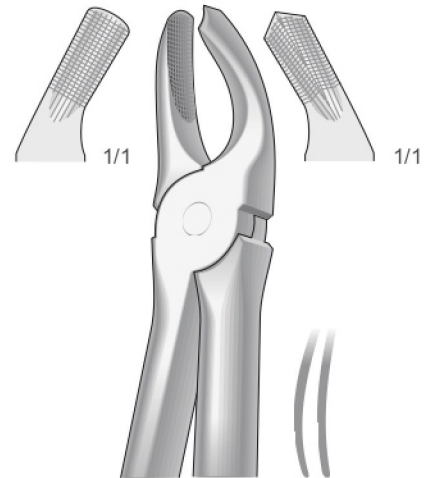

DI-18
Fig. 18

Obere Molaren, links
Upper molars, left
Molari superiori, sinistra
Molares superiores, izquierdos
Molaires supérieures, gauches



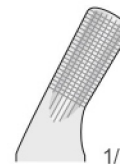

1/1



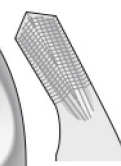

1/1



Zahnzangen, Englische Form
Extracting Forceps, English Pattern
Pinze per estrazione, Forma Inglese
Pinzas da extracción, Forma Inglesa
Daviers, Forme Anglaise



1/1

Obere Wurzeln und Schneidezähne
Upper Roots and incisors
Radici e incisivi superiori
Raíces y incisivos superiores
Racines et incisives supérieures

DI-29
Fig. 29



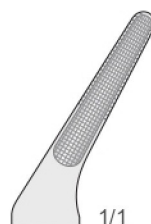

1/1

Obere Wurzeln
Upper Roots
Radici superiori
Raíces superiores
Racines supérieures

DI-30
Fig. 30



Zahnzangen, Englische Form
Extracting Forceps, English Pattern
Pinze per estrazione, Forma Inglese
Pinzas da extracción, Forma Inglesa
Daviers, Forme Anglaise



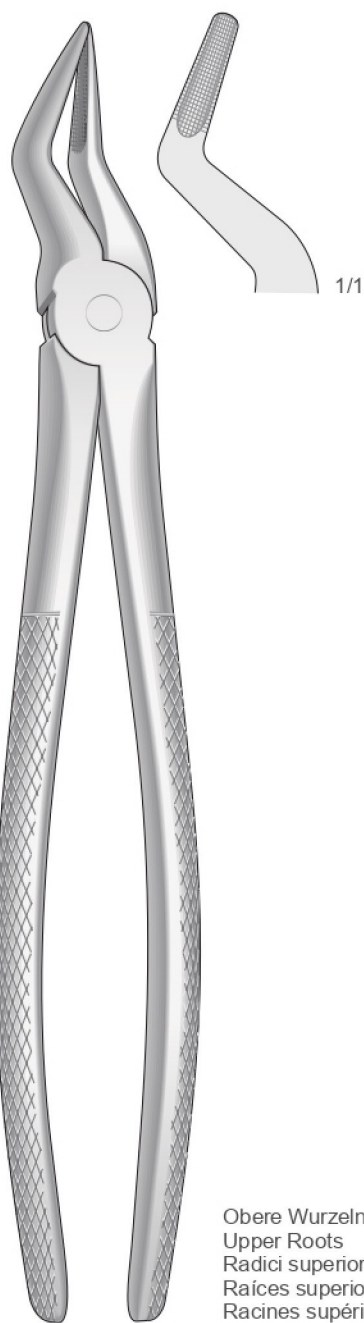

DI-51
Fig. ADM-51

Obere Wurzeln
Upper Roots
Radici superiori
Raíces superiores
Racines supérieures



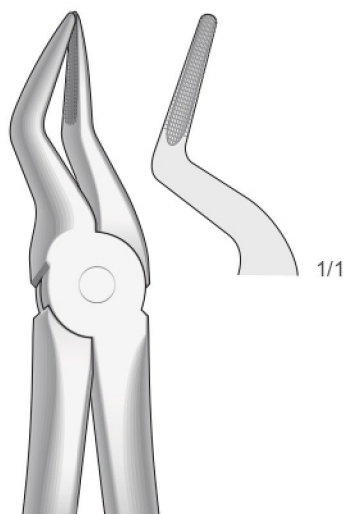

DI-51A
Fig. DI-51A

Obere Wurzeln
Upper Roots
Radici superiori
Raíces superiores
Racines supérieures



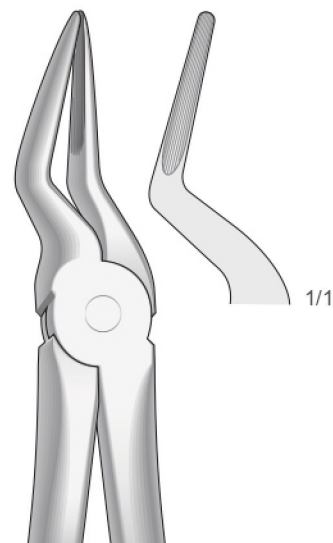

DI-51L
Fig. DI-51AL

Obere Wurzeln
Upper Roots
Radici superiori
Raíces superiores
Racines supérieures

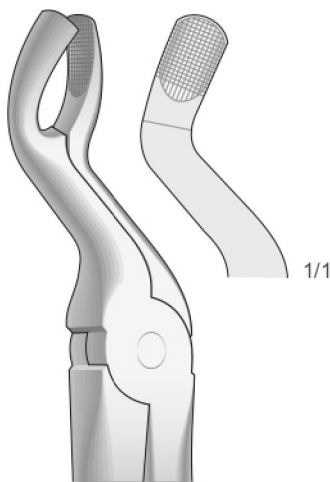

DI
Fig. 67A

Obere Dritte Molaren - Für Obere Weisheitszähne
Upper molars - For Upper wisdom teeth
Ottavi superiori - Per denti del giudizio superiori
Molares superiores - Para muelas del juicio superiores
Molaires supérieures - Pour dents de sagesse supérieures

Zahnzangen, Englische Form
Extracting Forceps, English Pattern
Pinze per estrazione, Forma Inglese
Pinzas da extracción, Forma Inglesa
Daviers, Forme Anglaise



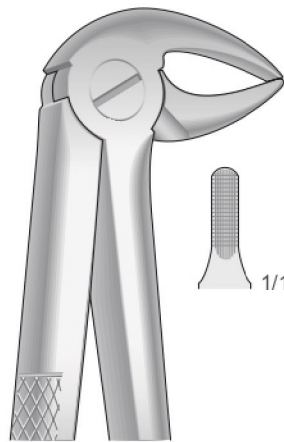

DI-33
Fig. 33

Untere Prämolaren, Schneidezähne und Wurzeln
Lower incisors, premolars and roots
Incisivi, premolari e radici inferiori
Incisivos, premolares y raíces inferiores
Incisives, prémolaires et racines inférieures



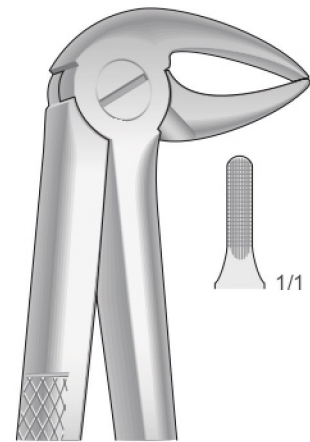

DI-33A
Fig. 33A

Untere Wurzeln, schlankes Maul
Lower roots, Slender jaw
Radici inferiori, morso stretto
Raíces inferiores, boca estrecha
Racines inférieures, avec un bec très fin



DI-13

Untere Eckzähne und Prämolaren
Lower cuspids and premolars
Canini e premolari inferiori
Caninos y premolares inferiores
Canines et prémolaires inférieures



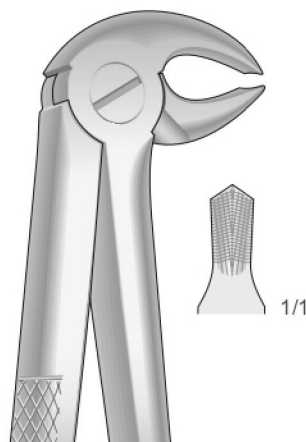

DI-22
Fig. 22

Untere Molaren
Lower molars
Molari inferiori
Molares inferiores
Molaires inférieures

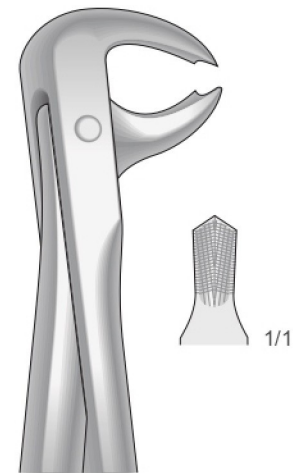

DI-73
Fig. 73

Untere Molaren
Lower molars
Molari inferiori
Molares inferiores
Molaires inférieures



Zahnzangen, Englische Form
Extracting Forceps, English Pattern
Pinze per estrazione, Forma Inglese
Pinzas da extracción, Forma Inglesa
Daviers, Forme Anglaise



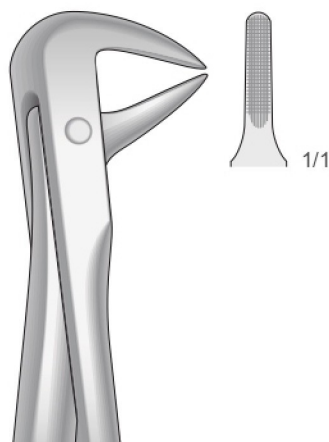

DI-74N
Fig. 74N

Untere Wurzeln, schneide-und Eckzähne
Lower roots, Incisors and bicuspid
Radici, incisivi e canini inferiori
Raíces, incisivos y caninos inferiores
Racines, incisives et canines inférieures



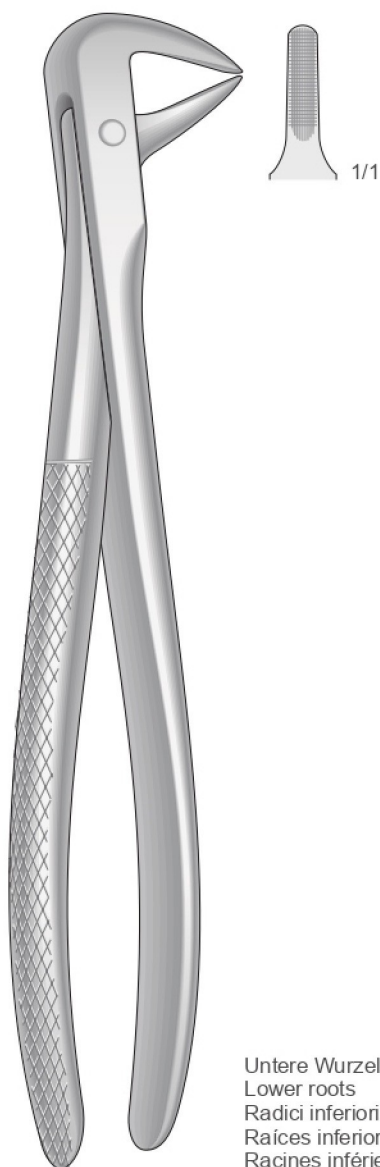

DI-74
Fig. 74

Untere Wurzeln
Lower roots
Radici inferiori
Raíces inferiores
Racines inférieures



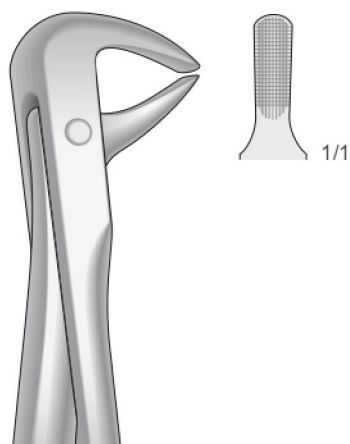

DI-75
Fig. 75

Untere Eckzähne und Prämolaren
Lower Cuspids and bicuspid
Canini e premolari inferiori
Caninos y premolares inferiores
Canines et prémolaires inférieures

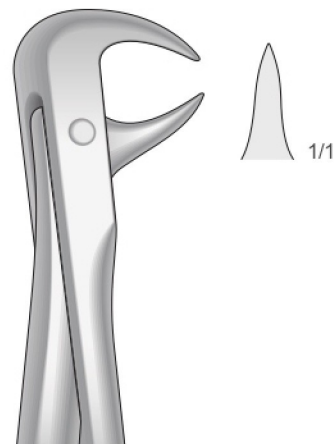

DI-86A
Fig. 86A

Untere Molaren
Lower molars
Molari inferiori
Molares inferiores
Molaires inférieures

Zahnzangen, Englische Form
Extracting Forceps, English Pattern
Pinze per estrazione, Forma Inglese
Pinzas da extracción, Forma Inglesa
Daviers, Forme Anglaise



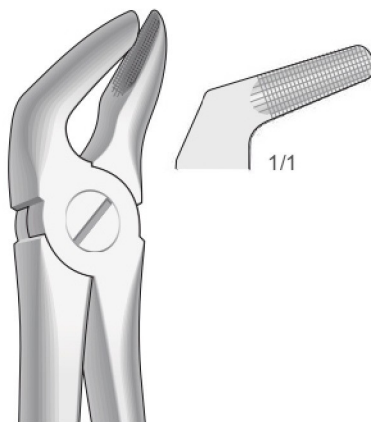

ADM-8
Fig. 8

Untere Prämolaren
Lower premolars
Premolari inferiori
Premolares inferiores
Prémolaires inférieures



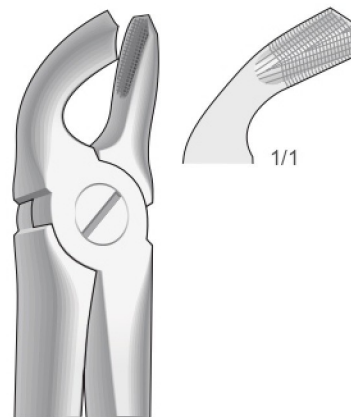

ADM-21
Fig. 21

Untere Weisheitszähne und Molaren
Lower wisdom teeth and molars
Denti del giudizio e molari inferiori
Muelas del juicio y Molares inferiores
Dents de sagesse et molaires inférieures



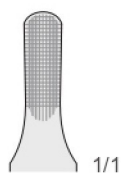

DI-4
Fig. 4

Untere Schneide- und Eckzähne
Lower Incisors and cuspids
Incisivi e canini inferiori
Incisivos y caninos inferiores
Incisives et canines inférieures



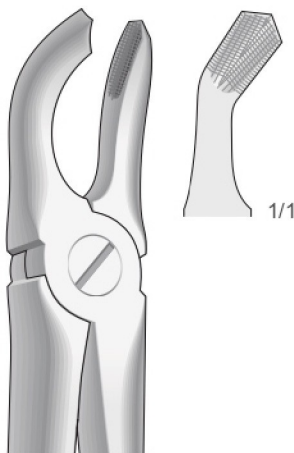

DI-79
Fig. 79

Untere Weisheitszähne
Lower wisdom teeth
Denti del giudizio inferiori
Muelas del juicio inferiores
Dent de sagesse inférieures



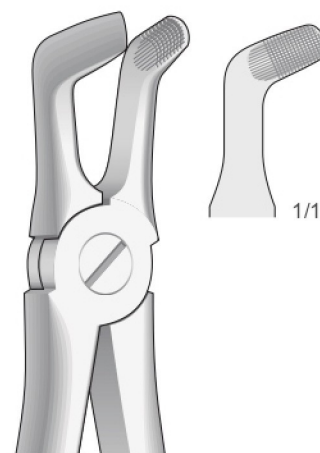

DI-79A
Fig. 79A

Untere Molaren und Weisheitszähne
Lower molars and wisdom teeth
Molari e denti del giudizio inferiori
Molares y muelas del juicio inferiores
Molaires et dent de sagesse inférieures

Zahnzangen, Englische Form
Extracting Forceps, English Pattern
Pinze per estrazione, Forma Inglese
Pinzas da extracción, Forma Inglesa
Daviers, Forme Anglaise



DI-87
Fig. 87

Untere Molaren
Lower molars
Molari inferiori
Molares inferiores
Molaires inférieures



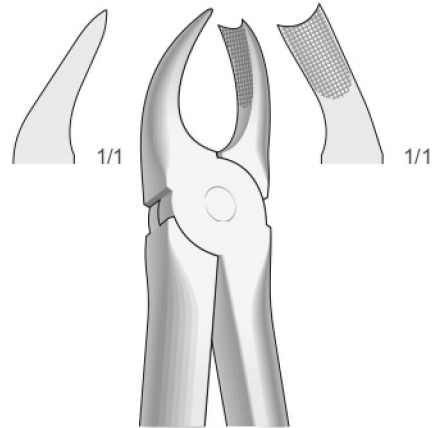

DI-89
Fig. 89

Obere Molaren, rechts
Upper molars, right
Molari superiori, destra
Molares superiores, derechos
Molaires supérieures, droites

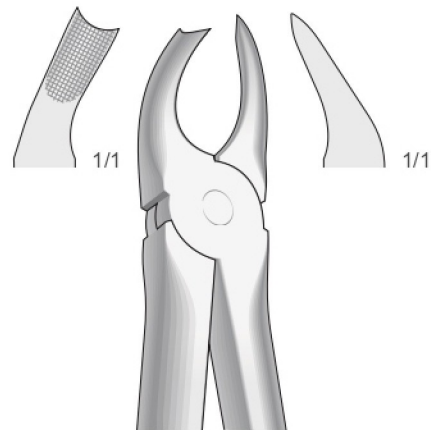

DI-90
Fig. 90

Obere Molaren, links
Upper molars, left
Molari superiori, sinistra
Molares superiores, izquierdos
Molaires supérieures, gauches



Zahnzangen, Englische Form
Extracting Forceps, English Pattern
Pinze per estrazione, Forma Inglese
Pinzas da extracción, Forma Inglesa
Daviers, Forme Anglaise



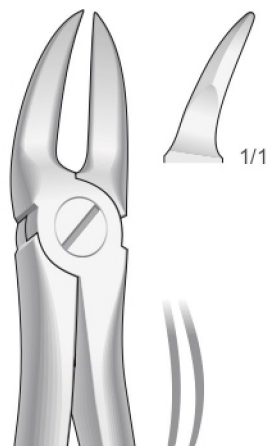

DI-55
Fig. 55

Zum Trennen oberer Molarenwurzeln
For separating upper molar roots
Per radici dei molari superiori, presa in profondità
Para partir raices de molares superiores, profundo
Pour séparer les racines des molaires supérieures



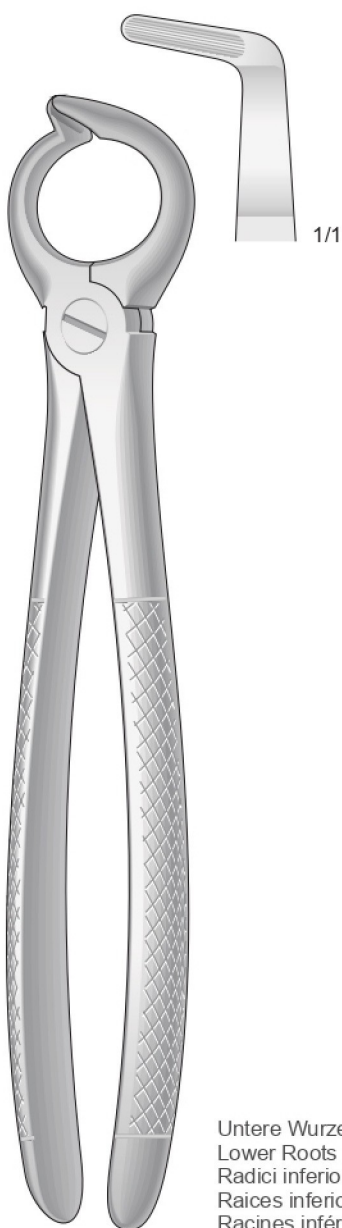

DI-68
Fig. 68

Untere Wurzeln
Lower Roots
Radici inferiori
Raices inferiores
Racines inférieures



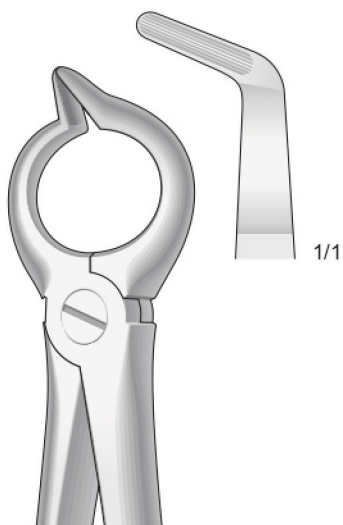

DI-68A
Fig. 68A

Untere Wurzeln
Lower Roots
Radici inferiori
Raices inferiores
Racines inférieures

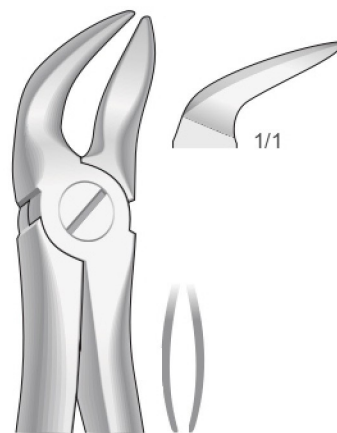

DI-56
Fig. 56

Zum Trennen Unterer Molarenwurzeln
For separating lower molar roots
Per radici dei molari inferiori, presa in profondità
Para partir raices de molares inferiores, profundo
Pour séparer les racines des molaires inférieures



Zahnzangen, Englische Form
Extracting Forceps, English Pattern
Pinze per estrazione, Forma Inglese
Pinzas da extracción, Forma Inglesa
Daviers, Forme Anglaise



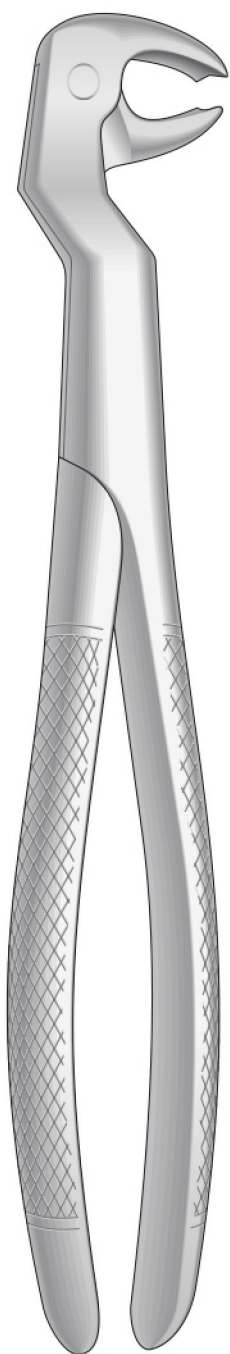

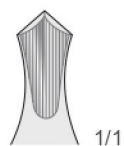

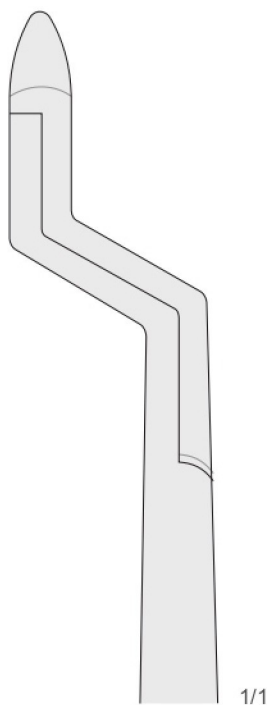

Untere Molaren und Weisheitszähne, rechts
Lower molars and wisdom teeth, right
Molari e denti del giudizio inferiori, a destra
Molares y muelas del juicio inferiores, derecha
Molaires et dent de sagesse inférieures, droites

ROUTURIER
DI-22 1/2 R

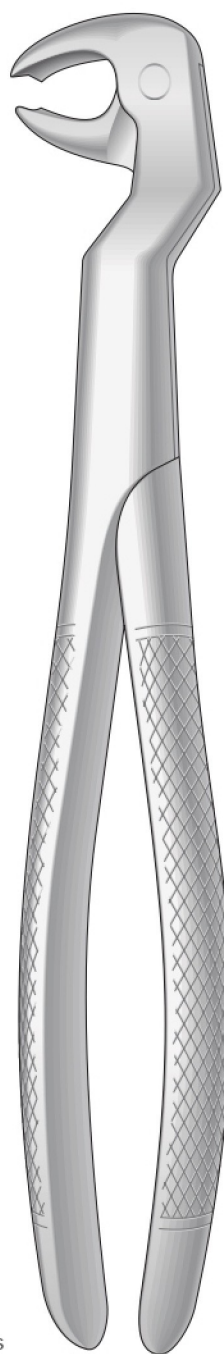

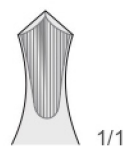

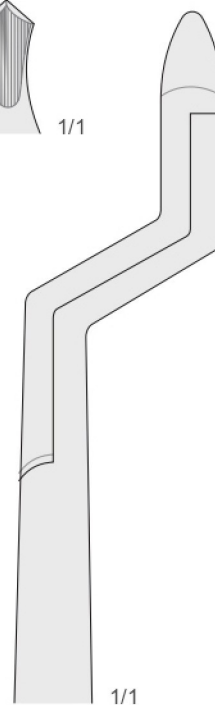

Untere Molaren und Weisheitszähne, links
Lower molars and wisdom teeth, left
Molari e denti del giudizio inferiori, a sinistra
Molares y muelas del juicio inferiores, izquierda
Molaires et dent de sagesse inférieures, gauches

ROUTURIER
DI-22 1/2 L





Zahnzangen, Englische Form
Extracting Forceps, English Pattern
Pinze per estrazione, Forma Inglese
Pinzas da extracción, Forma Inglesa
Daviers, Forme Anglaise



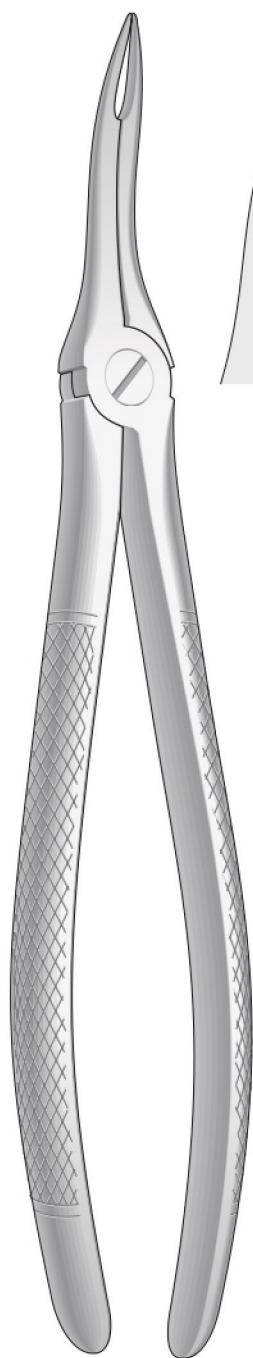

DI-49
Fig. 49

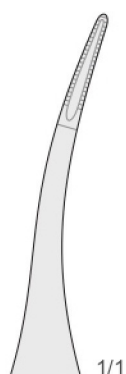

1/1

DI-48
Fig. 48 - 44

Obere Wurzeln
Upper roots
Radici superiori
Raíces superiores
Racines supérieures



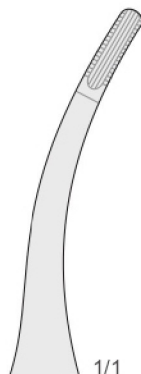

1/1



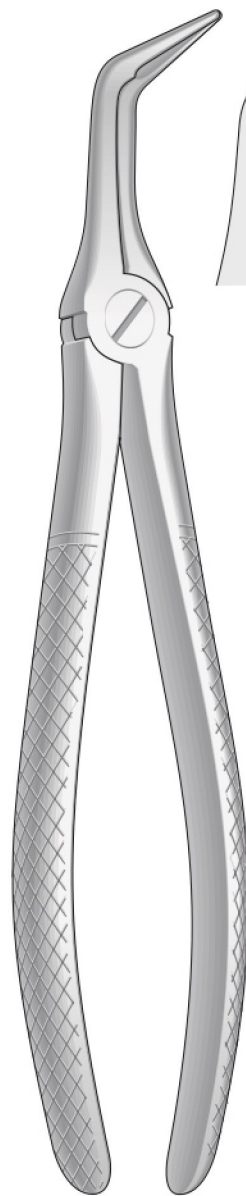

DI-46L
Fig. 46L



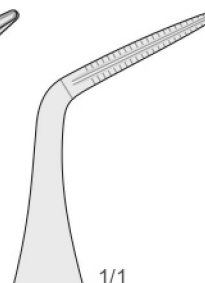

1/1

Untere Wurzeln
Lower roots
Radici inferiori
Raíces inferiores
Racines inférieures

Obere Wurzeln sehr feine
Upper very fine roots
Radici superiori molto sottili
Raíces superiores muy finas
Racines supérieures très fines



Zahnzangen, Paßformgriff
Extracting Forceps, Anatomical Handle
Pinze per estrazione, Manico anatomico
Pinzas da extracción, Mango anatómico
Daviers, Manche anatomique



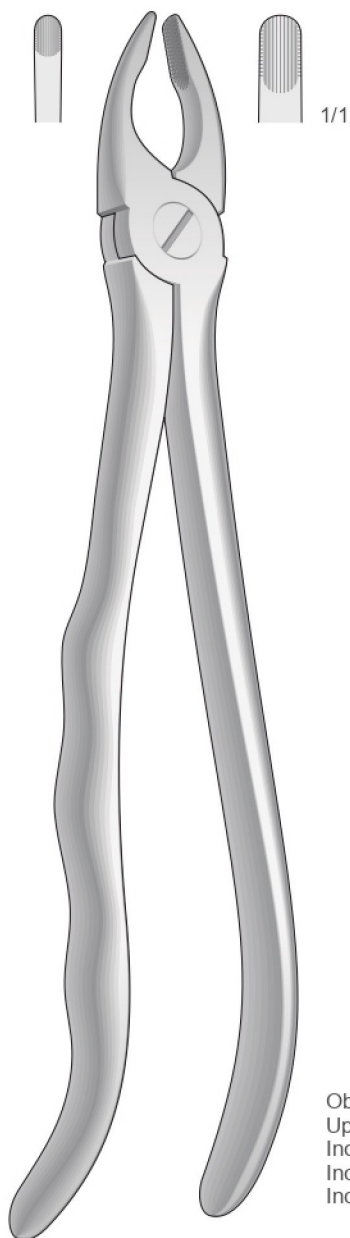

DI-S-3AN
Fig. 3

Obere Schneide- und Eckzähne
Upper incisors and cuspids
Incisivi e canini superiori
Incisivos y caninos superiores
Incisives et canines supérieures



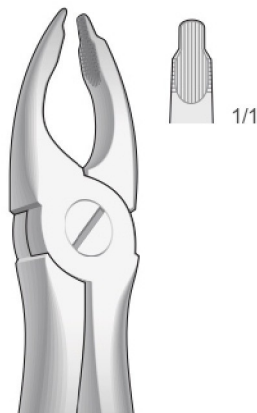

DI-S-34
Fig. 34

Obere Schneide- und Eckzähne
Upper incisors and cuspids
Incisivi e canini superiori
Incisivos y caninos superiores
Incisives et canines supérieures



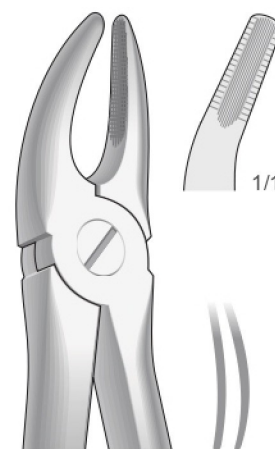

DI-S-7
Fig. 7

Obere Prämolaren
Upper premolars
Premolari superiori
Premolares superiores
Prémolaires supérieures

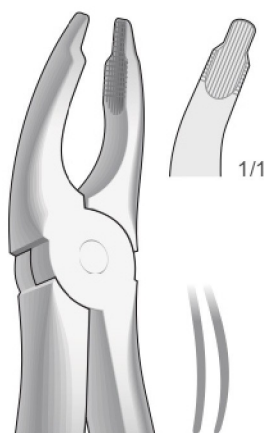

DI-S-35
Fig. 35

Obere Schneidezähne und Prämolaren, tiefgreifend
Upper incisors and bicuspid, deep-gripping
Incisivi e premolari superiori, presa in profondità
Incisivos y premolares superiores, a gran calado
Incisives et prémolaires supérieures, à attaque profonde



Zahnzangen, Paßformgriff
Extracting Forceps, Anatomical Handle
Pinze per estrazione, Manico anatomico
Pinzas da extracción, Mango anatómico
Daviers, Manche anatomique

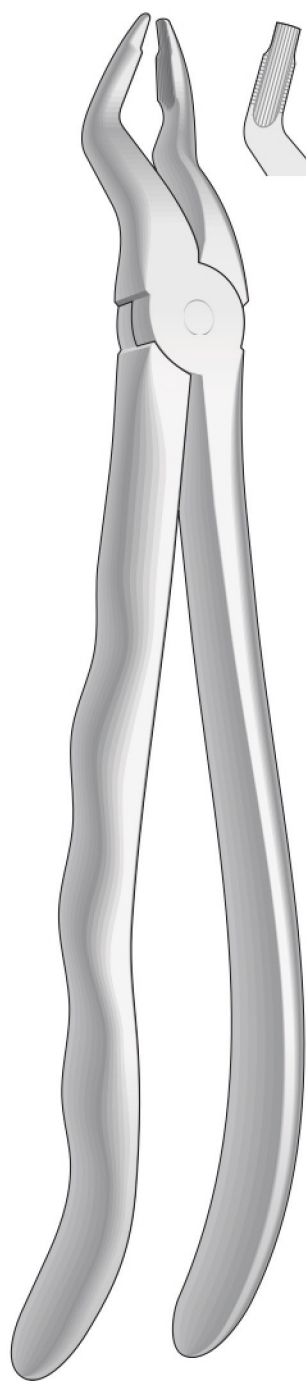

DI-S-31
Fig. 31

Obere Prämolaren
Upper premolars
Premolari superiori
Premolares superiores
Prémolaires supérieures



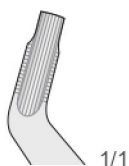

1/1

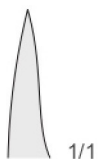

1/1

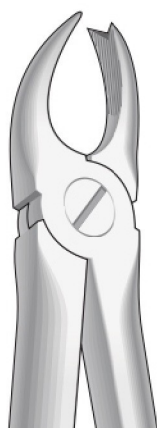

DI-S-66R
Fig. 66R (89)

Obere Molaren, rechts
Upper molars, right
Molari superiori, destra
Molares superiores, derechos
Molaires supérieures, droites



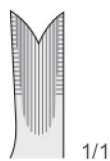

1/1

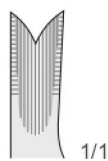

1/1



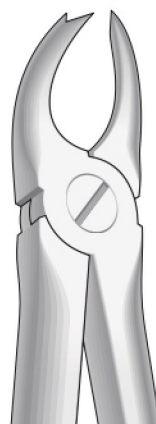

DI-S-66L
Fig. 66L (90)

Obere Molaren, links
Upper molars, left
Molari superiori, sinistra
Molares superiores, izquierdos
Molaires supérieures, gauches



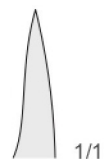

1/1

Zahnzangen, Paßformgriff
Extracting Forceps, Anatomical Handle
Pinze per estrazione, Manico anatomico
Pinzas da extracción, Mango anatómico
Daviers, Manche anatomique



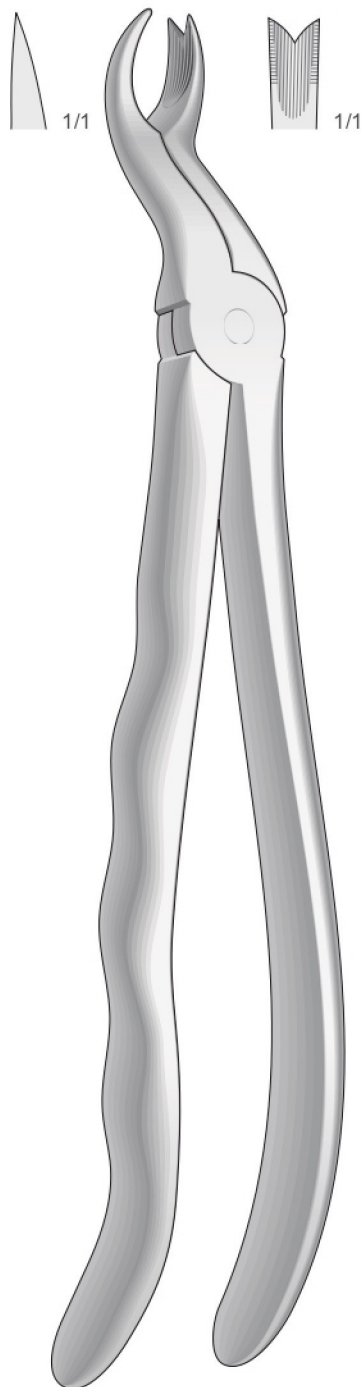

DI-S-67R
Fig. 67R

Obere Molaren, rechts
Upper molars, right
Molari superiori, destra
Molares superiores, derechos
Molaires supérieures, droites



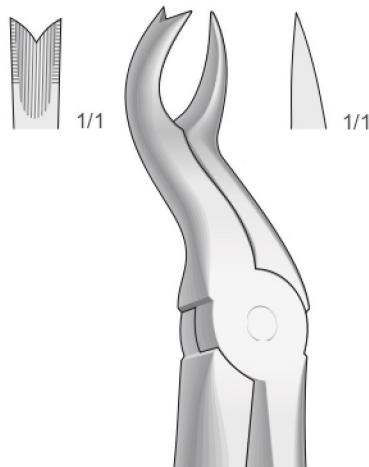

DI-S-67L
Fig. 67L

Obere Molaren, links
Upper molars, left
Molari superiori, sinistra
Molares superiores, izquierdos
Molaires supérieures, gauches

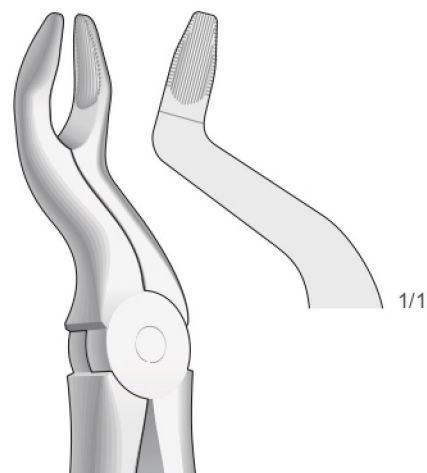

DI-S-67N
Fig. 67N

Obere Molaren
Upper molars
Molari superiori
Molares superiores
Molaires supérieures





Zahnzangen, Paßformgriff
Extracting Forceps, Anatomical Handle
Pinze per estrazione, Manico anatomico
Pinzas da extracción, Mango anatómico
Daviers, Manche anatomique

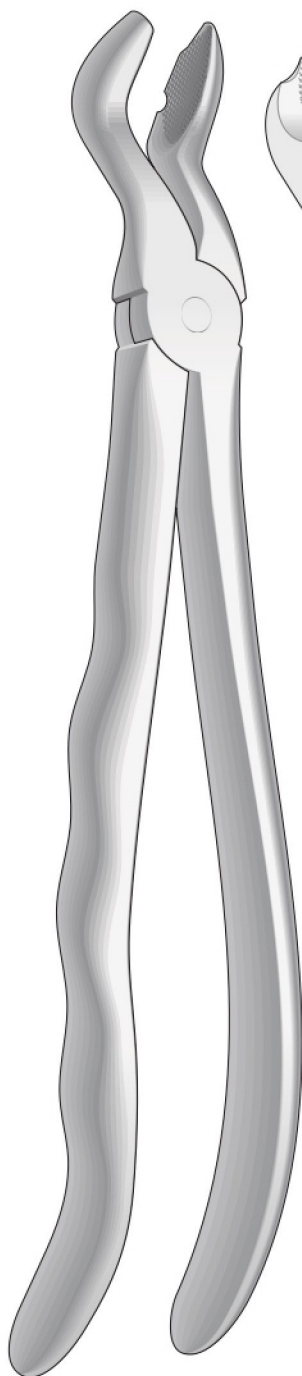

FELSCH
DI-S-80
Fig. 80



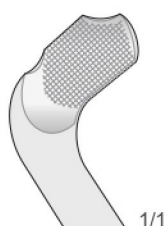

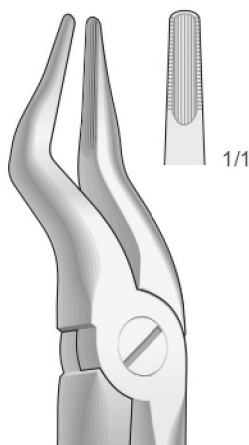

DI-S-51B
Fig. ADM-51B

Obere Dritte Molaren
Upper molars
Ottavi superiori
Molares superiores
Molaires supérieures



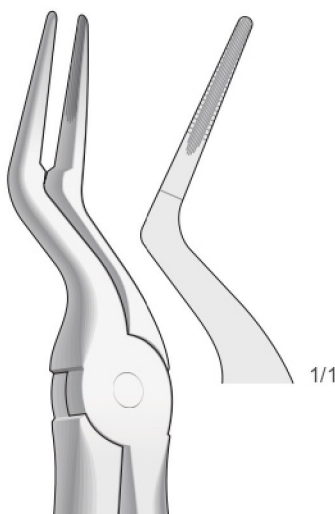

DI-S-97
Fig. 97

Obere Wurzelplitterzange
Upper Root Fragments
Frammenti e radici superiori
Fragmentos de raíces superiores
Fragments des racines supérieures



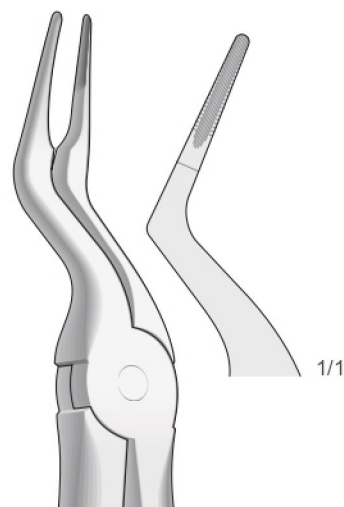

DI-S-97B
Fig. 97B

Obere Wurzelplitterzange
Upper Root Fragments
Frammenti e radici superiori
Fragmentos de raíces superiores
Fragments des racines supérieures

Für obere Weisheitszähne, mit Fangvorrichtung
For upper wisdom teeth, with retaining device
Denti del giudizio superiori, con dispositivo di presa
Muelas del juicio superiores, con dispositivo de retencion
Pour dents de sagesse supérieures, mors conçus pour recueillir la dent



Zahnzangen, Paßformgriff
Extracting Forceps, Anatomical Handle
Pinze per estrazione, Manico anatomico
Pinzas da extracción, Mango anatómico
Daviers, Manche anatomique

Obere Wurzeln sehr feine
Upper very fine roots
Radici superiori molto sottili
Raíces superiores muy finas
Racines supérieures très fines



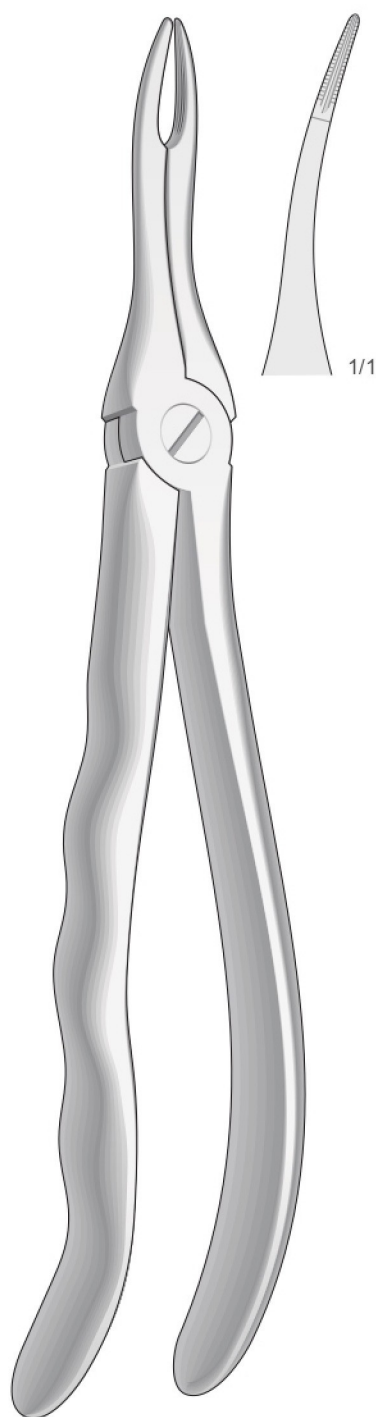

DI-S-49
Fig. 49



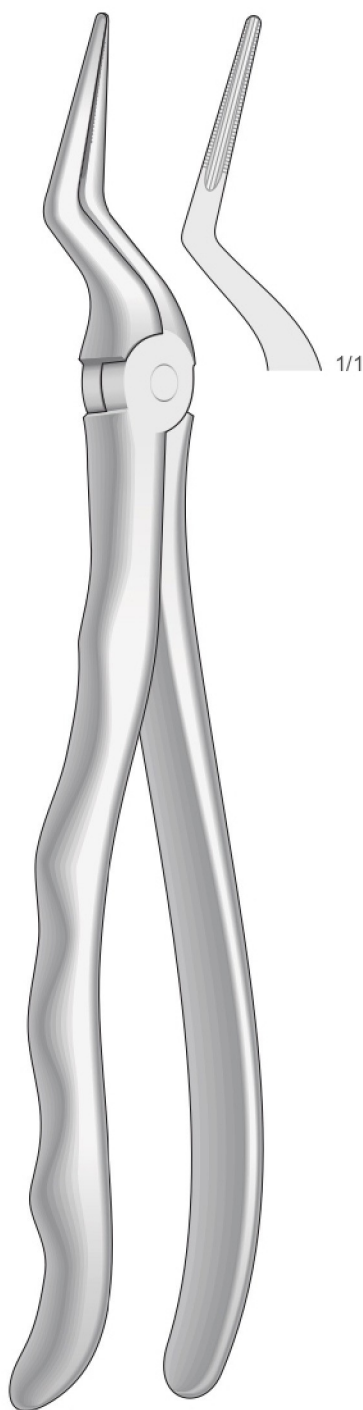

DI-S-51LX
Fig. 51LX



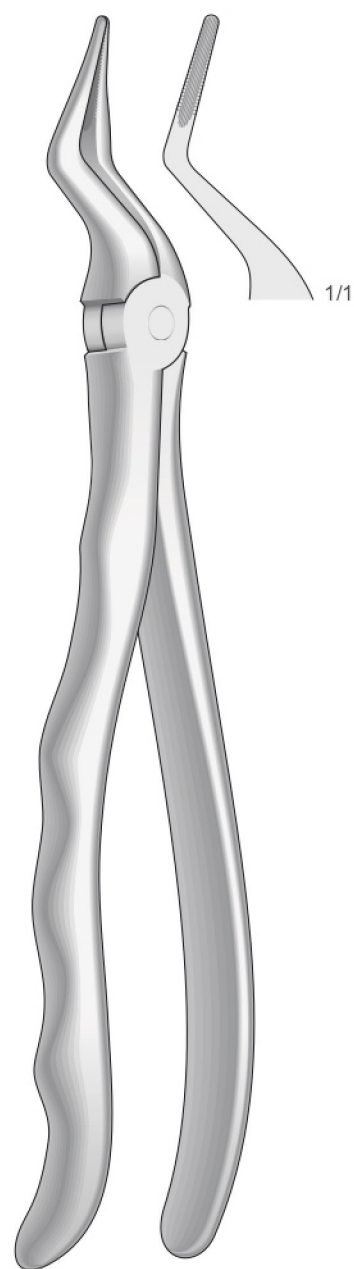

DI-S-351S
Fig. 351S



Zahnzangen, Paßformgriff
Extracting Forceps, Anatomical Handle
Pinze per estrazione, Manico anatomico
Pinzas da extracción, Mango anatómico
Daviers, Manche anatomique

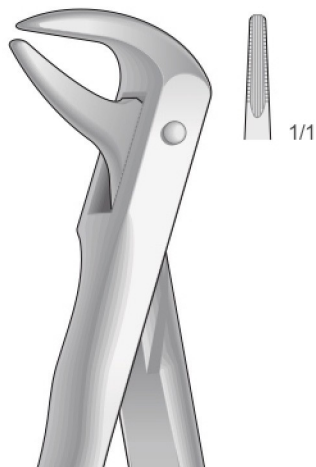

DI-I-74N
Fig. 74N

Untere Wurzeln Schneide- und Eckzähne
Lower roots, incisors and cuspids
Radici, incisivi e canini inferiori
Raíces, incisivos y caninos inferiores
Racines, incisives et canines inférieures

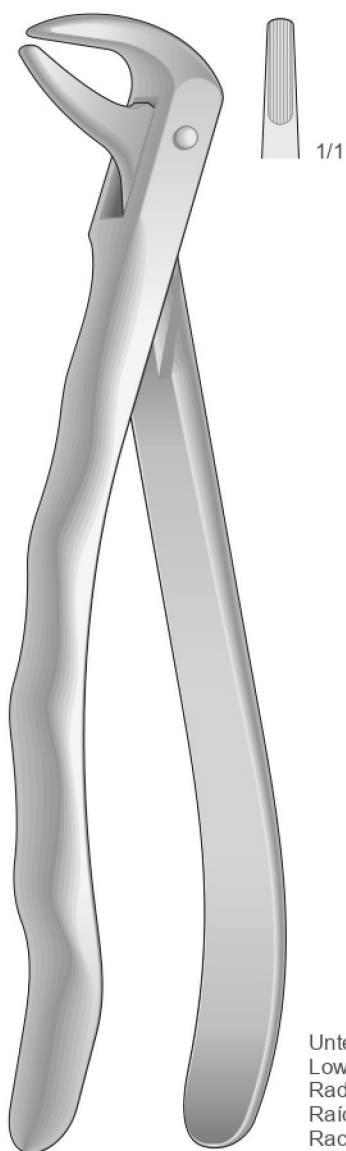

DI-I-74
Fig. 74



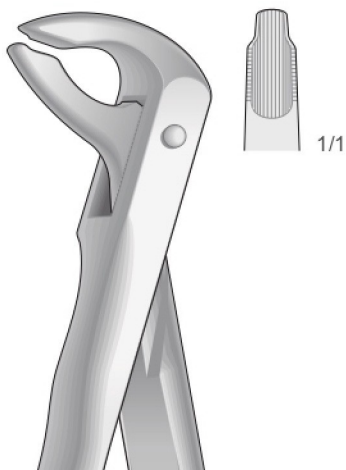

DI-I-36
Fig. 36

Untere Wurzeln Schneide- und Eckzähne
Lower roots, incisors and cuspids
Radici, incisivi e canini inferiori
Raíces, incisivos y caninos inferiores
Racines, incisives et canines inférieures



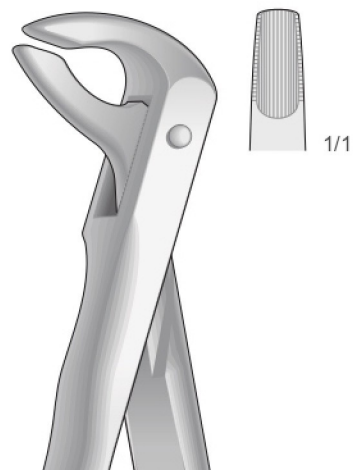

DI-I-36N
Fig. 36N

Untere Wurzeln Schneide- und Eckzähne
Lower roots, incisors and cuspids
Radici, incisivi e canini inferiori
Raíces, incisivos y caninos inferiores
Racines, incisives et canines inférieures

Untere Wurzeln Schneide- und Eckzähne
Lower roots, incisors and cuspids
Radici, incisivi e canini inferiori
Raíces, incisivos y caninos inferiores
Racines, incisives et canines inférieures

Zahnzangen, Paßformgriff
Extracting Forceps, Anatomical Handle
Pinze per estrazione, Manico anatomico
Pinzas da extracción, Mango anatómico
Daviers, Manche anatomique



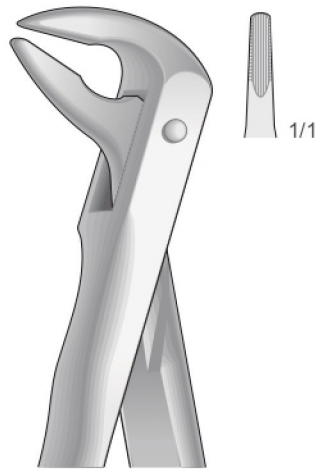

DI-I-59
Fig. 59

Untere Wurzelplitterzange
Lower Root Fragments
Frammenti e radici inferiori
Fragmentos de raíces inferiores
Fragments des racines inférieures



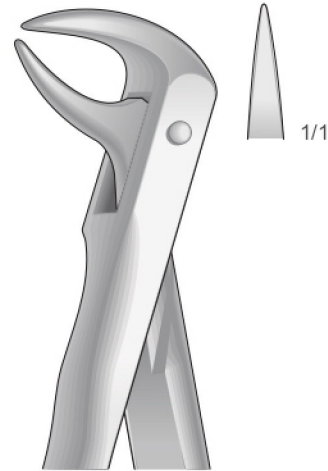

DI-I-86C
Fig. 86C

Untere Molaren mit kariesen oder abgebrochenen Kronen
Lower molars with carious or broken caps
Molari inferiori con corone cariate o spezzate
Molares inferiores con coronas rotas o cariadas
Molaires inférieures avec couronnes cariées ou cassées



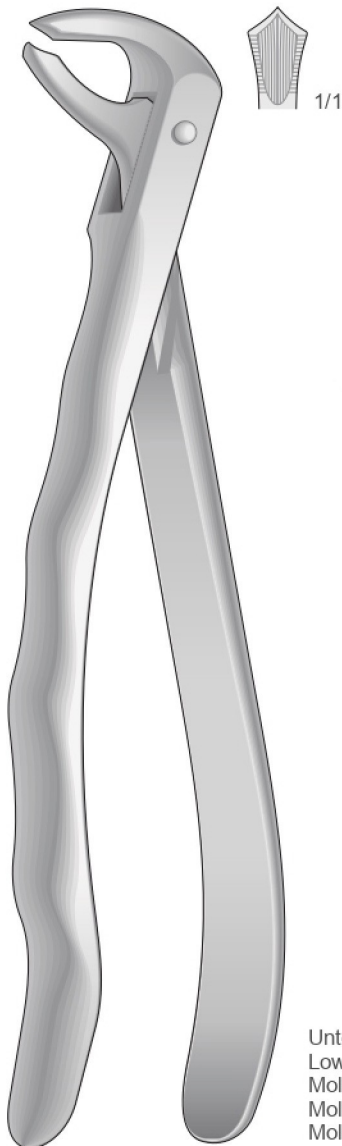

DI-I-73
Fig. 73

Untere Molaren
Lower molars
Molari inferiori
Molares inferiores
Molaires inférieures



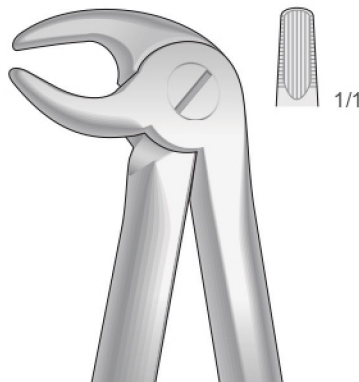

DI-I-13
Fig. 13

Untere Prämolaren und Eckzähne
Lower premolars and cuspids
Canini e premolari inferiori
Caninos y premolares inferiores
Canines et prémolaires inférieures



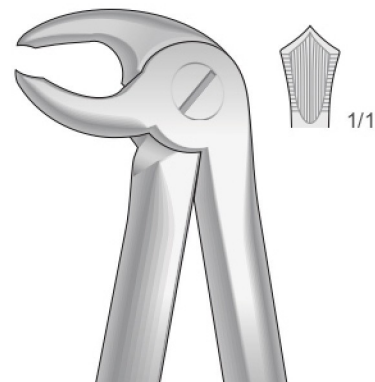

ADM-I-22
Fig. 22

Untere Molaren
Lower molars
Molari inferiori
Molares inferiores
Molaires inférieures



Zahnzangen, Paßformgriff
Extracting Forceps, Anatomical Handle
Pinze per estrazione, Manico anatomico
Pinzas da extracción, Mango anatómico
Daviers, Manche anatique

Untere Weisheitszähne
Lower wisdom teeth
Denti del giudizio inferiori
Muelas del juicio inferiores
Dent de sagesse inférieures

Untere Prämolaren
Lower premolars
Premolari inferiori
Premolares inferiores
Prémolaires inférieures

Untere Molaren
Lower Molars
Molari inferiori
Molares inferiores
Molaires inférieures



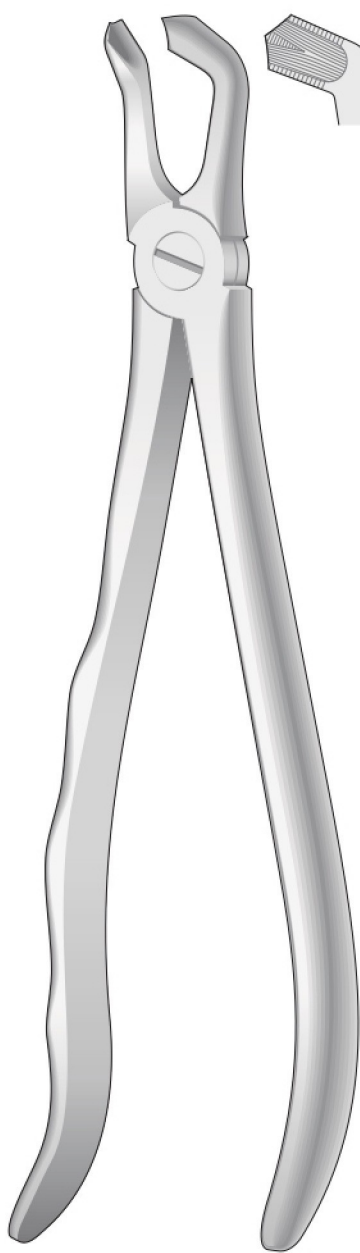

DI-I-79
Fig. 79



DI-I-79N
Fig. 79N



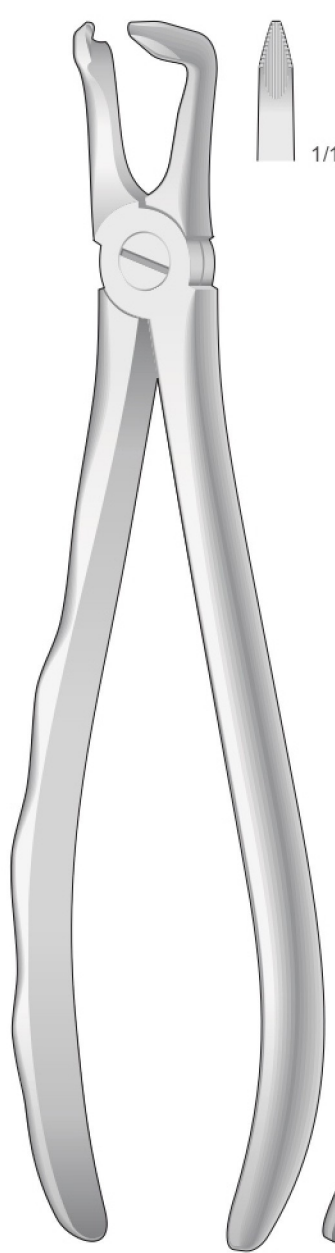

DI-I-46N
Fig. 46N



DI-I-87
Fig. 87



Zahnzangen, Paßformgriff
Extracting Forceps, Anatomical Handle
Pinze per estrazione, Manico anatomico
Pinzas da extracción, Mango anatómico
Daviers, Manche anatomique



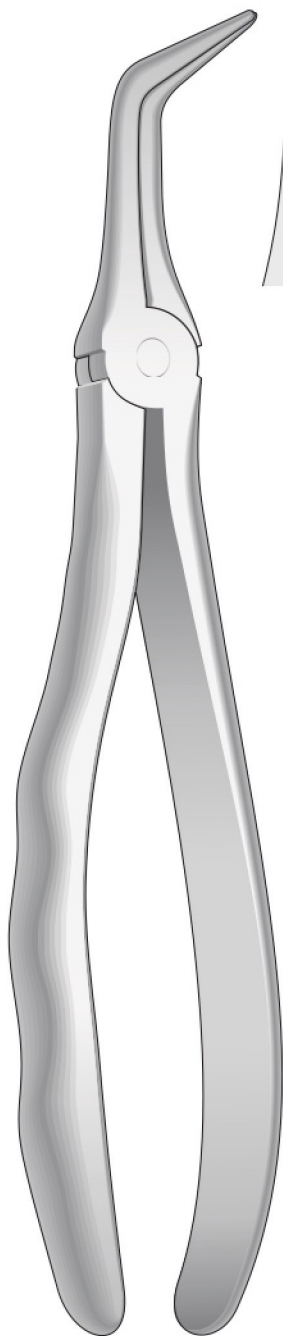

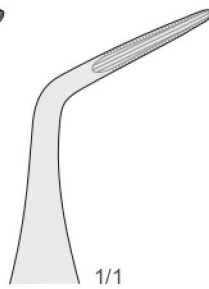

1/1

Untere Wurzeln
Lower roots
Radici inferiori
Raíces inferiores
Racines inférieures

DI-I-46LX
Fig. 46LX



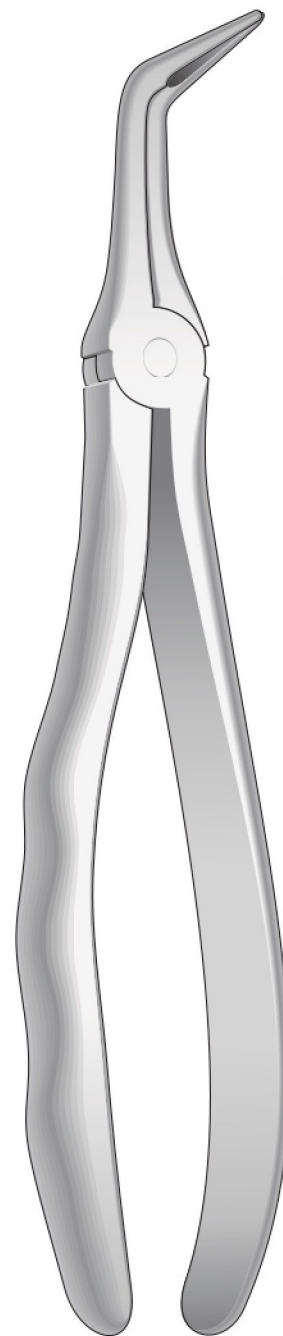

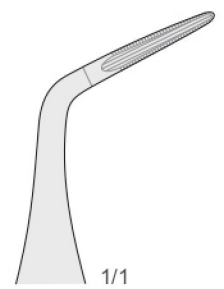

1/1

Untere Wurzeln
Lower roots
Radici inferiori
Raíces inferiores
Racines inférieures

DI-I-46L
Fig. 46L





Zahnzangen, Paßformgriff
Extracting Forceps, Anatomical Handle
Pinze per estrazione, Manico anatomico
Pinzas da extracción, Mango anatómico
Daviers, Manche anatomique

Untere Molaren und Weisheitszähne
Lower molars and wisdom teeth
Molari e denti del giudizio inferiori
Molares y muelas del juicio inferiores
Molaires et dent de sagesse inférieures



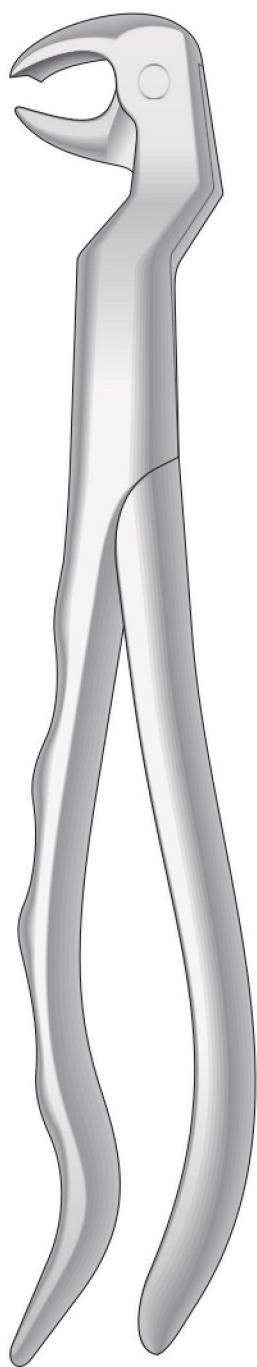

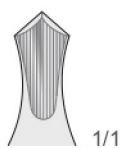

Links
Left
Sinistra
Izquierdos
Gauches

DI-I-22 1/2 L



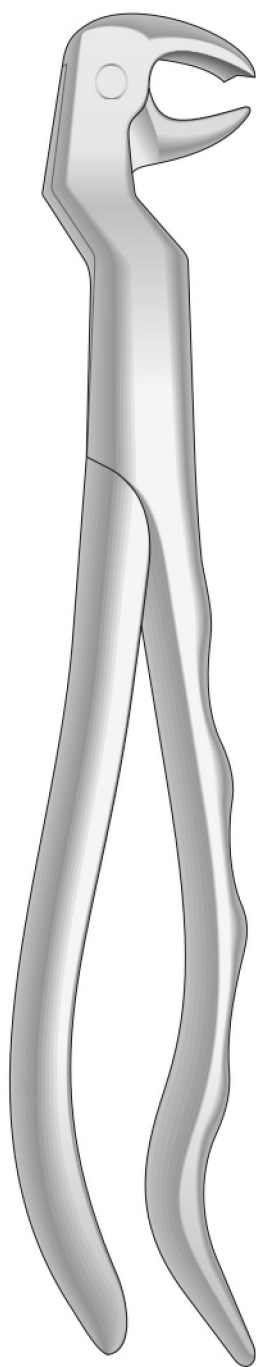

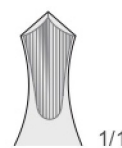

Rechts
Right
Destra
Derechos
Droites

DI-I-22 1/2 R





Zahnzangen, Paßformgriff
Extracting Forceps, Anatomical Handle
Pinze per estrazione, Manico anatomico
Pinzas da extracción, Mango anatómico
Daviers, Manche anatomique

Untere Wurzeln sehr feine
Lower very fine roots
Radici inferiori molto sottili
Raíces inferiores muy finas
Racines inférieures très fines



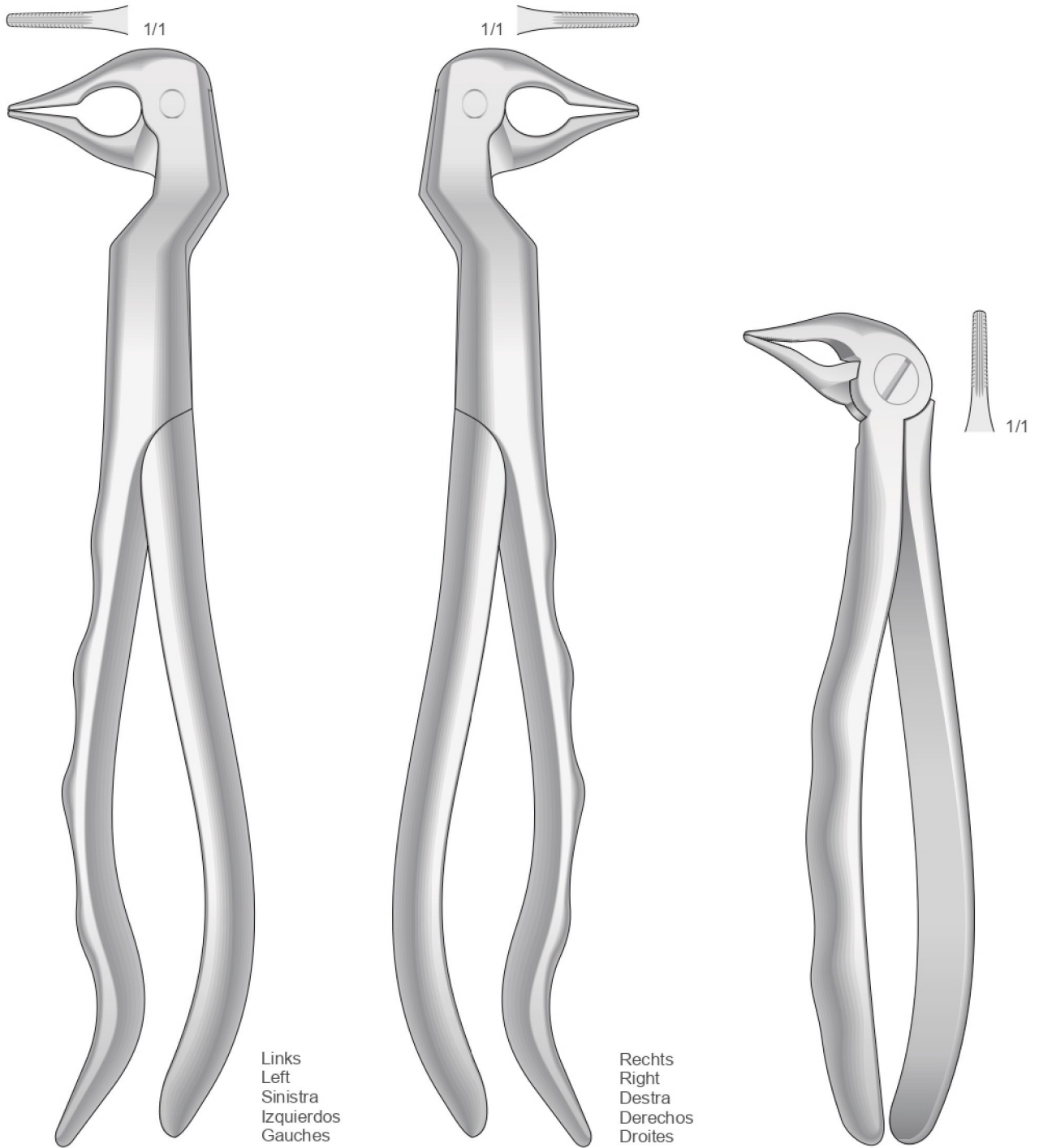

DI-I-133 L
Fig.133

DI-I-133 R
Fig.133

DI-I-333S
Fig.333S

Links
Left
Sinistra
Izquierdos
Gauches

Rechts
Right
Destra
Derechos
Droites



Zahnzangen, Amerikanische Form
Extracting Forceps, American Pattern
Pinze per estrazione, Forma Americana
Pinzas da extracción, Forma Americana
Daviers, Forme Américaine



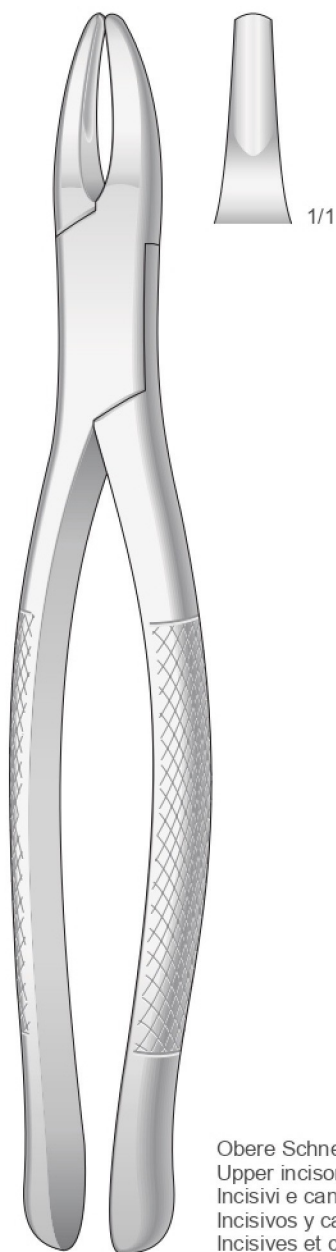

DI-AM-1
Fig. 1

Obere Schneide- und Eckzähne
Upper incisors and cuspids
Incisivi e canini superiori
Incisivos y caninos superiores
Incisives et canines supérieures



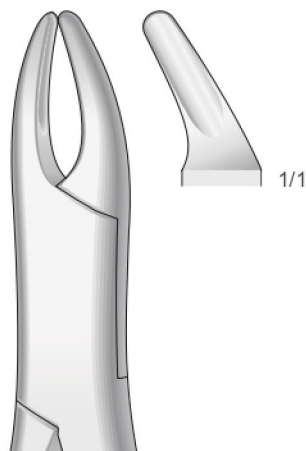

CRYER
DI-AM-150
Fig. 150

Obere Prämolaren, Schneidezähne, Wurzeln
Upper Bicuspid, incisors and roots
Premolari, incisivi e radici superiori
Premolares, incisivos y raíces superiores
Prémolaires, incisives et racines supérieures



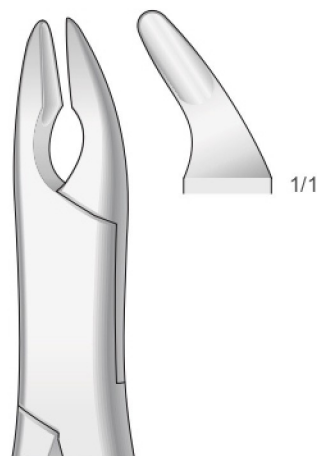

CRYER
DI-AM-150A
Fig. 150A

Obere Prämolaren, Schneidezähne, Wurzeln
Upper Bicuspid, incisors and roots
Premolari, incisivi e radici superiori
Premolares, incisivos y raíces superiores
Prémolaires, incisives et racines supérieures

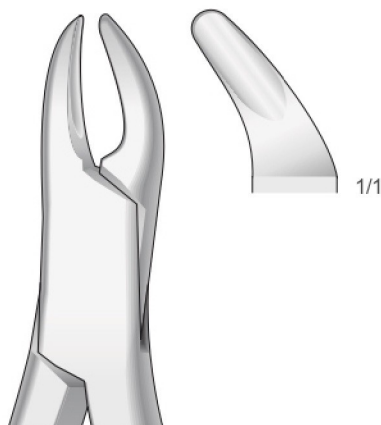

DI-AM-62
Fig. 62

Schneidezähne, Prämolaren, Milchzähne
Incisors, premolars, deciduous teeth
Incisivi, premolari, denti da latte
Incisivos, premolares, dientes de leche
Incisives, prémolaires, dents de lait





Zahnzangen, Amerikanische Form
Extracting Forceps, American Pattern
Pinze per estrazione, Forma Americana
Pinzas da extracción, Forma Americana
Daviers, Forme Américaine

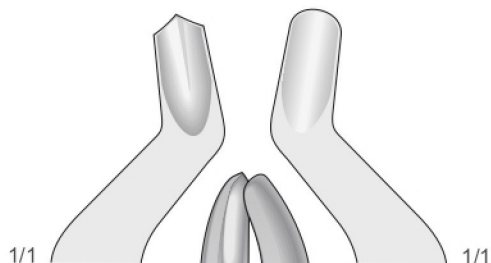

DI-AM-53R
Fig. 53R



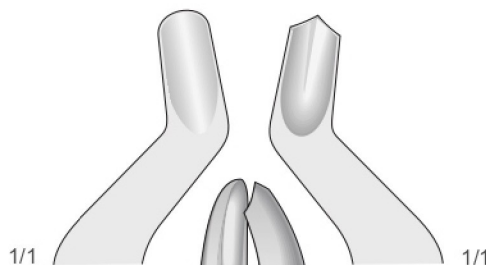

DI-AM-53L
Fig. 53L

Obere Molaren, Links
Upper Molars, Left
Molari superiori, Sinistra
Molares superiores, Izquierdos
Molaires supérieures, Gauches



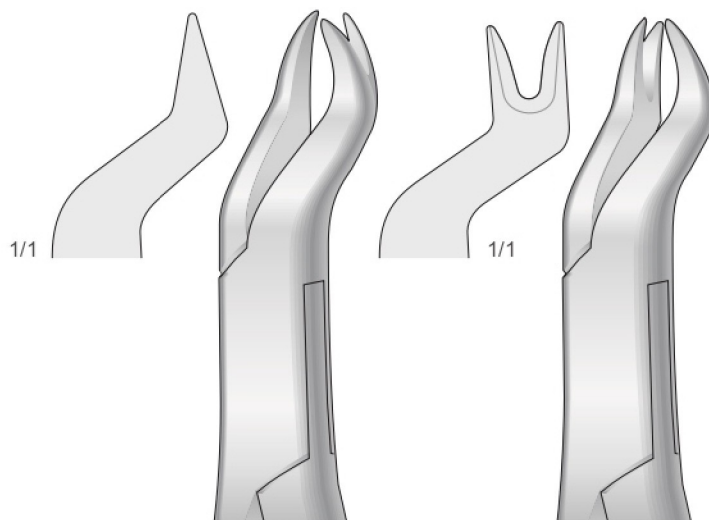

NEVIUS
DI-AM-88R
Fig. 88R

Obere Molaren, Rechts
Upper Molars, Right
Molari superiori, Destra
Molares superiores, Derechos
Molaires supérieures, Droites

NEVIUS
DI-AM-88L
Fig. 88L

Obere Molaren, Links
Upper Molars, Left
Molari superiori, Sinistra
Molares superiores, Izquierdos
Molaires supérieures, Gauches

Zahnzangen, Amerikanische Form
Extracting Forceps, American Pattern
Pinze per estrazione, Forma Americana
Pinzas da extracción, Forma Americana
Daviers, Forme Américaine



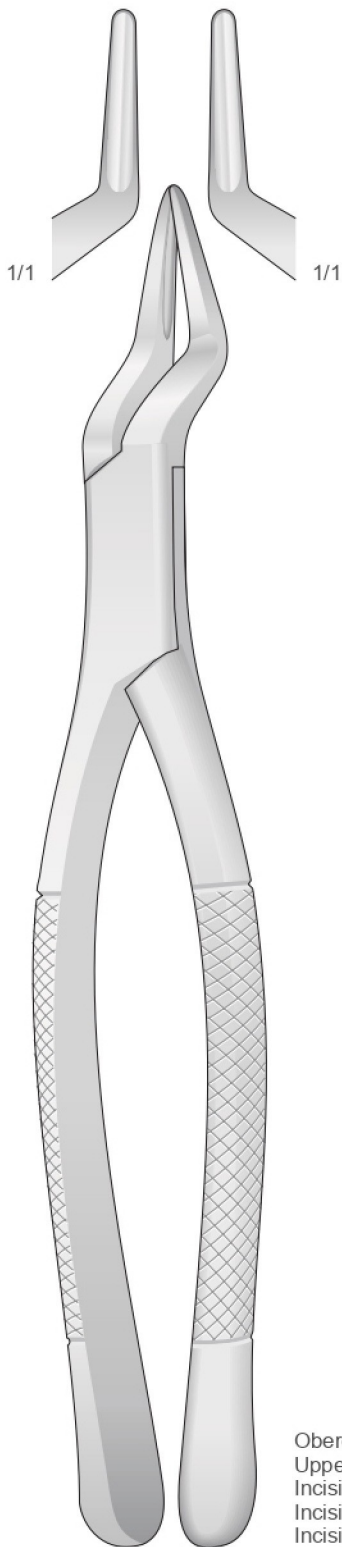

DI-AM-65
Fig.65

Obere Schneidezähne und Wurzeln
Upper Incisors and Roots
Incisivi e radici superiori
Incisivos y raíces superiores
Incisives et racines supérieures



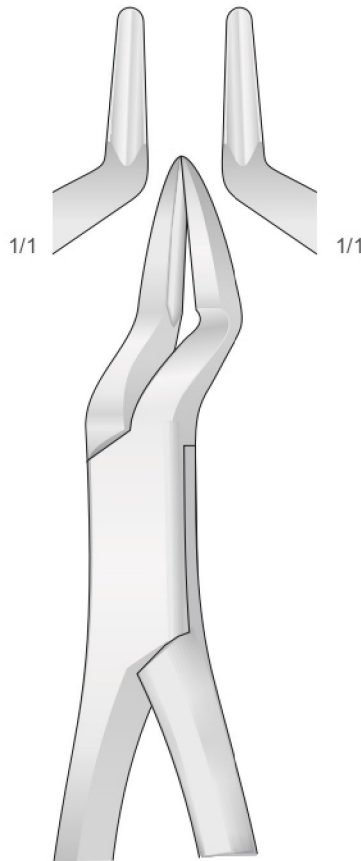

PARMLY
DI-AM-32A
Fig. 32A

Obere Wurzeln und Prämolaren
Upper Roots and Premolars
Radici e premolari superiori
Raices y premolares superiores
Racines et prémolaires supérieures

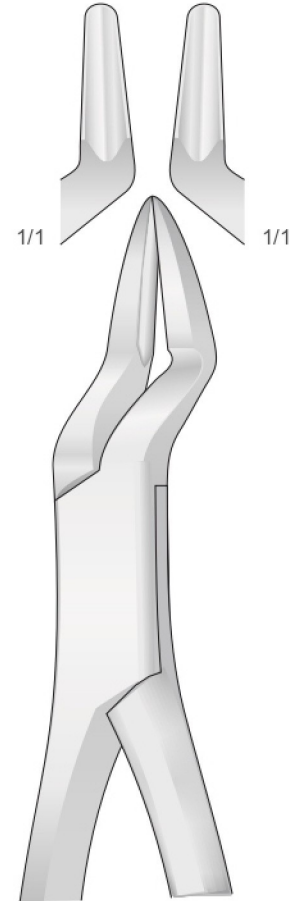

PARMLY
DI-AM-32
Fig. 32

Obere Prämolaren und Molaren
Upper Premolars and Molars
Premolari e molari superiori
Premolares y Molares superiores
Prémolaires et Molaires supérieures





Zahnzangen, Amerikanische Form
Extracting Forceps, American Pattern
Pinze per estrazione, Forma Americana
Pinzas da extracción, Forma Americana
Daviers, Forme Américaine



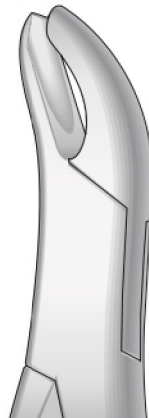

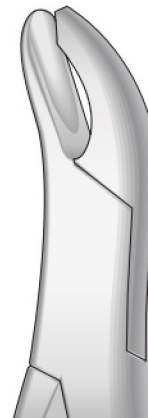

HARRIS
DI-AM-18R
Fig. 18R

HARRIS
DI-AM-18L
Fig. 18L

Obere Molaren, Rechts
Upper Molars, Right
Molari superiori, Destra
Molares superiores, Derechos
Molaires supérieures, Droites

Obere Molaren, Links
Upper Molars, Left
Molari superiori, Sinistra
Molares superiores, Isquierdos
Molaires supérieures, Gauches



DI-AM-24
Fig. 24

Obere Molaren
Upper Molars
Molari superiori
Molares superiores
Molaires supérieures

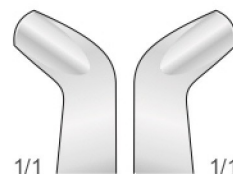

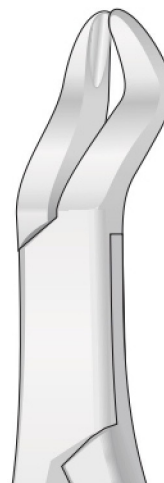

DI-AM-210
Fig. 210

Obere Molaren
Upper Molars
Molari superiori
Molares superiores
Molaires supérieures



Zahnzangen, Amerikanische Form
Extracting Forceps, American Pattern
Pinze per estrazione, Forma Americana
Pinzas da extracción, Forma Americana
Daviers, Forme Américaine



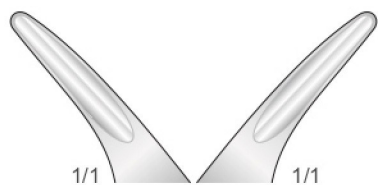

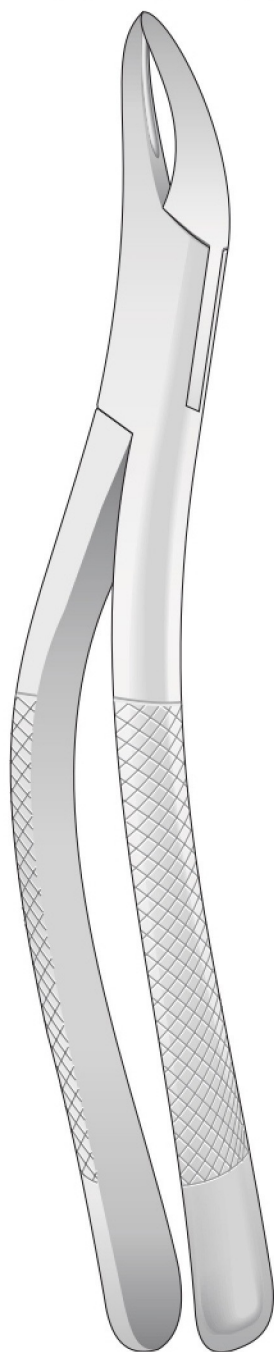

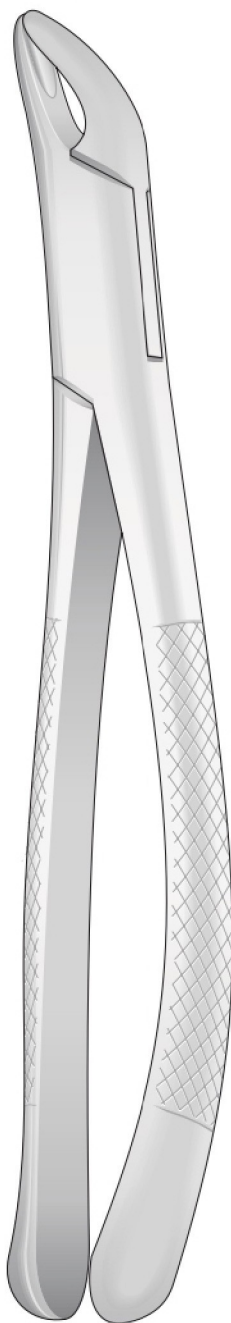

Obere und Untere
Upper and lower
Superiori e inferiori
Superiores y inferiores
Supérieures et inférieures

Wurzeln
Roots
Radici
Raíces
Racines

Untere
Lower
Inferiori
Inferiores
Inférieures

Schneidezähne, Prämolaren, Wurzeln
Incisors, Premolars, Roots
Incisivi, premolari, radici
Incisivos, premolares, raices
Incisives, prémolaires, racines

HULL
DI-AM-101
Fig. 101

Für Eckzähne und Prämolaren,
Universalzange und Kinderzange
For canines and Premolars,
Universal and Tooth forceps for children
Canini e premolari,
universale e per bambini
Caninos y premolares,
universal y para niños
Canines et prémolaires,
universel et pour enfants

TOMES
DI-AM-69
Fig.69

CRYER
DI-AM-1 DI-51
Fig.1 DI-51



Zahnzangen, Amerikanische Form
Extracting Forceps, American Pattern
Pinze per estrazione, Forma Americana
Pinzas da extracción, Forma Americana
Daviers, Forme Américaine



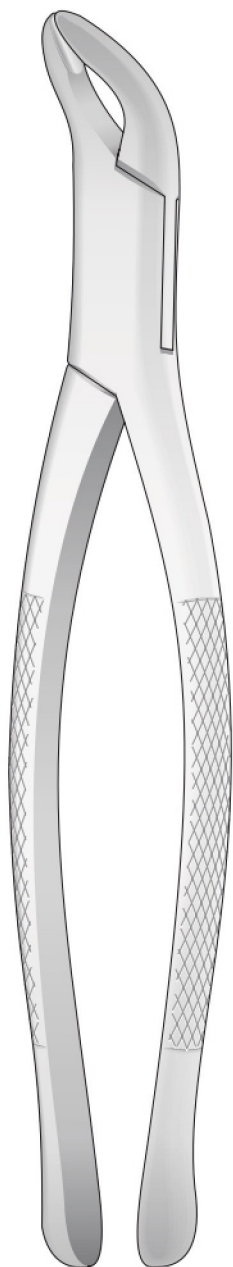

DI-AM-203
Fig. 203

Untere Schneidezähne, Prämolaren, Wurzeln
Lower Incisors, Premolars, Roots
Incisivi, premolari, radici inferiori
Incisivos, premolares, raíces inferiores
Incisives, prémolaires, racines inférieures



DI-AM-17
Fig. 17

Untere Molaren
Lower Molars
Molari inferiori
Molares inferiores
Molaires inférieures

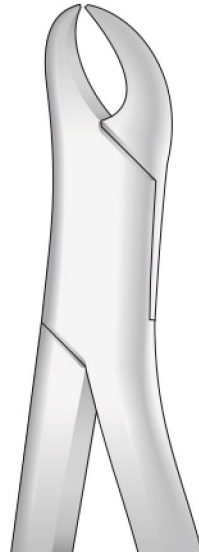

DI-AM-23
Fig. 23

Untere Molaren
Lower Molars
Molari inferiori
Molares inferiores
Molaires inférieures



Zahnzangen, Amerikanische Form
Extracting Forceps, American Pattern
Pinze per estrazione, Forma Americana
Pinzas da extracción, Forma Americana
Daviers, Forme Américaine



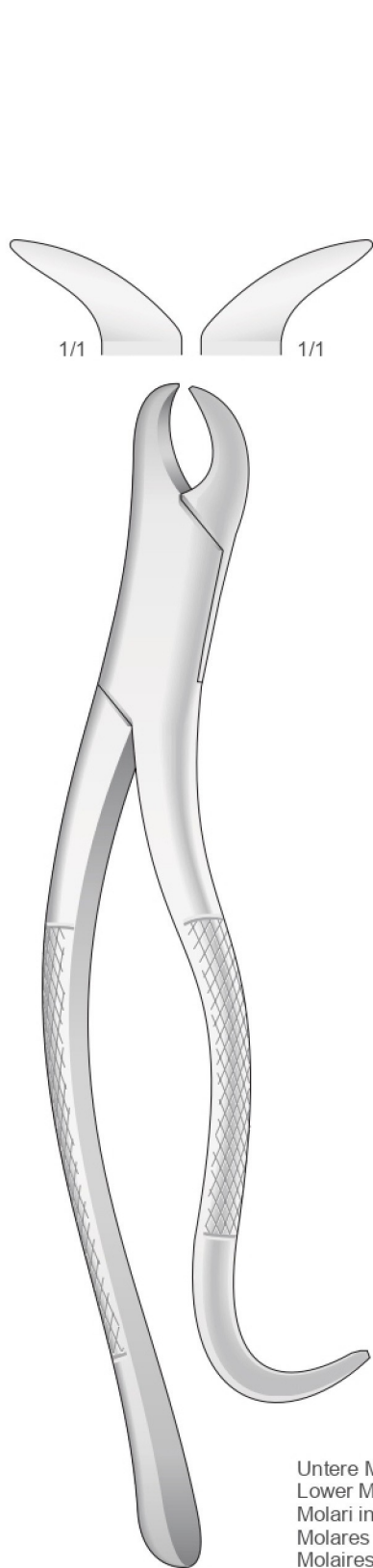

DI-AM-16
Fig. 16

Untere Molaren
Lower Molars
Molari inferiori
Molares inferiores
Molaires inférieures



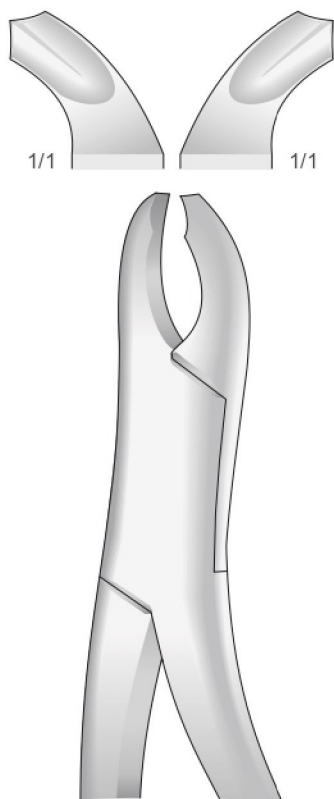

HARRIS
DI-AM-15
Fig. 15

Untere Molaren
Lower Molars
Molari inferiori
Molares inferiores
Molaires inférieures

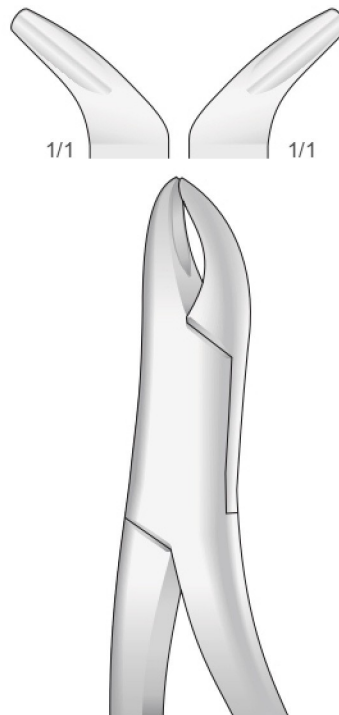

DI-AM-103
Fig. 103

Untere Schneidezähne, Prämolaren, Wurzeln
Lower Incisors, Premolars, Roots
Incisivi, premolari, radici inferiori
Incisivos, premolares, raices inferiores
Incisives, prémolaires, racines inférieures



Zahnzangen, Amerikanische Form
Extracting Forceps, American Pattern
Pinze per estrazione, Forma Americana
Pinzas da extracción, Forma Americana
Daviers, Forme Américaine



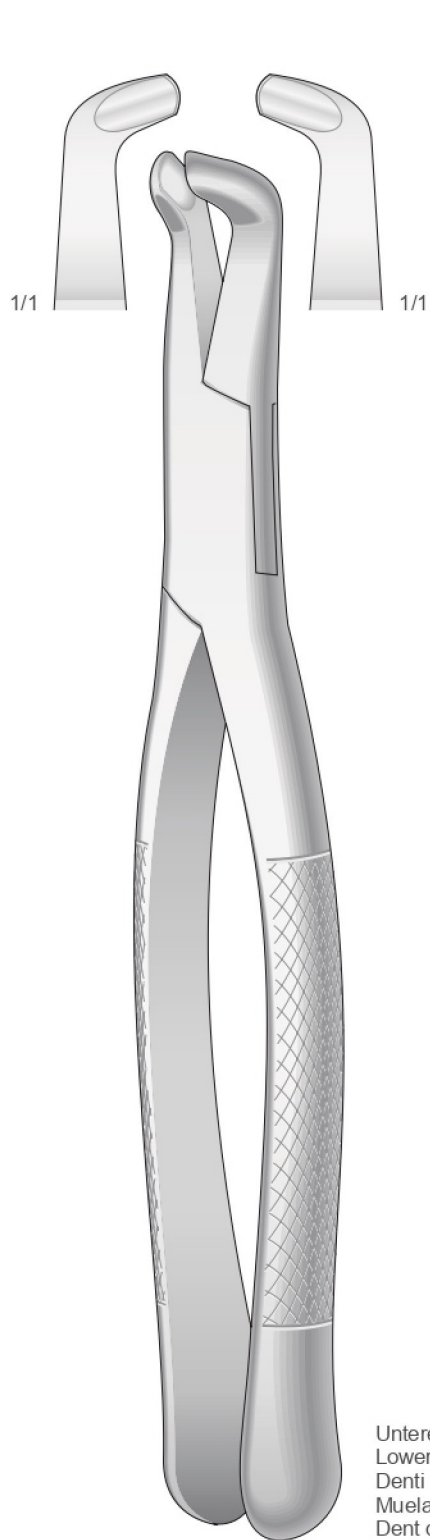

DI-AM-222
Fig. 222

Untere Weisheitszähne
Lower wisdom teeth
Denti del giudizio inferiori
Muelas del juicio inferiores
Dent de sagesse inférieures



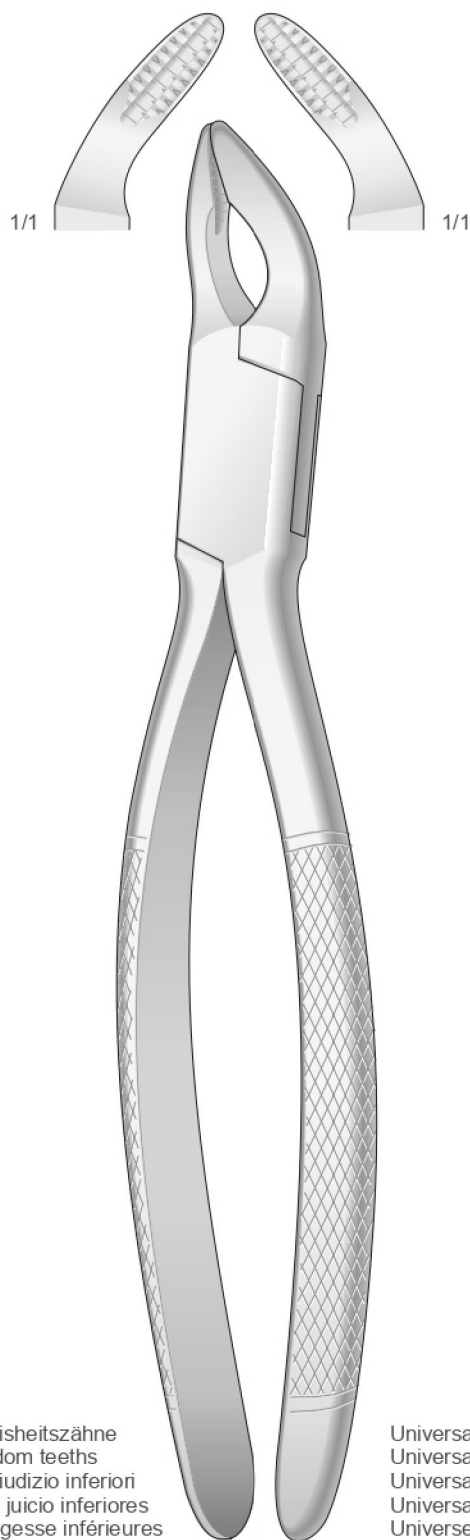

COHEN
DI-AM-250

Universal
Universal
Universale
Universal
Universel

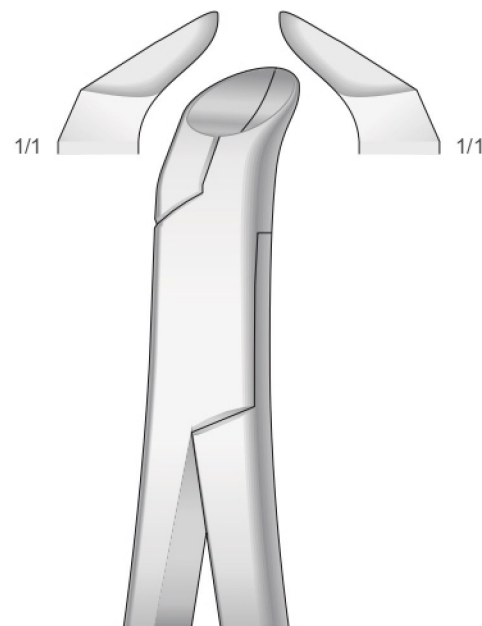

PHYSICK
DI-AM-5
Fig. 5

Untere Weisheitszähne
Lower wisdom teeth
Denti del giudizio inferiori
Muelas del juicio inferiores
Dent de sagesse inférieures





Zahnzangen, Amerikanische Form
Extracting Forceps, American Pattern
Pinze per estrazione, Forma Americana
Pinzas da extracción, Forma Americana
Daviers, Forme Américaine



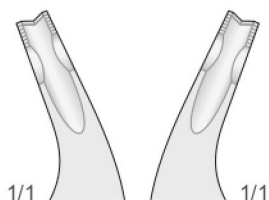

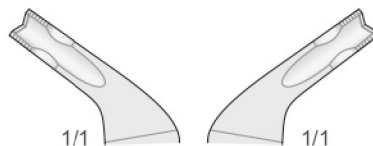

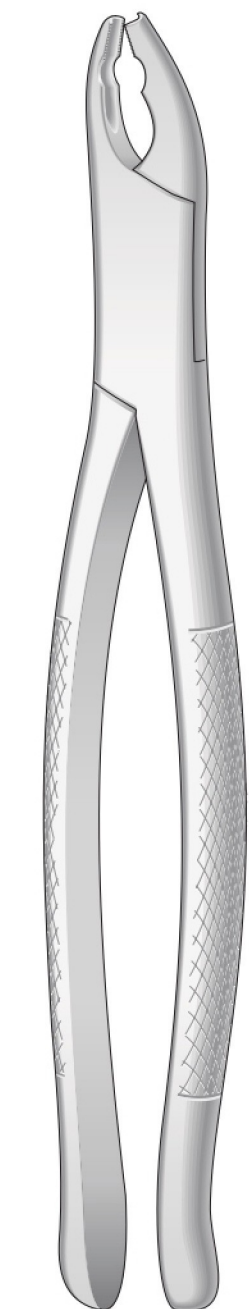

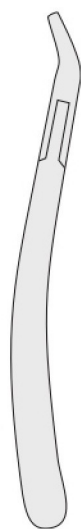

Obere
Upper
Superiori
Superiores
Supérieures

Prämolaren, Schneidezähne und Wurzeln
Bicuspid, incisors and roots
Premolari, incisivi e radici
Premolares, incisivos y raíces
Premolaires, incisives et racines



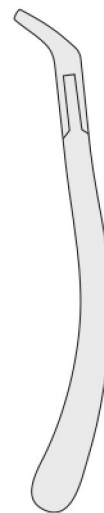

Untere
Lower
Inferiori
Inferiores
Inférieures

Prämolaren, Schneidezähne und Wurzeln
Bicuspid, incisors and roots
Premolari, incisivi e radici
Premolares, incisivos y raíces
Premolaires, incisives et racines

DI-AM-150X
Fig. 150AS

DI-AM-1ADM-51X
Fig. 1ADM-51AS





Zahnzangen, Amerikanische Form
Extracting Forceps, American Pattern
Pinze per estrazione, Forma Americana
Pinzas da extracción, Forma Americana
Daviers, Forme Américaine

Für Kinder
For children
Per bambini
Para niños
Pour enfants



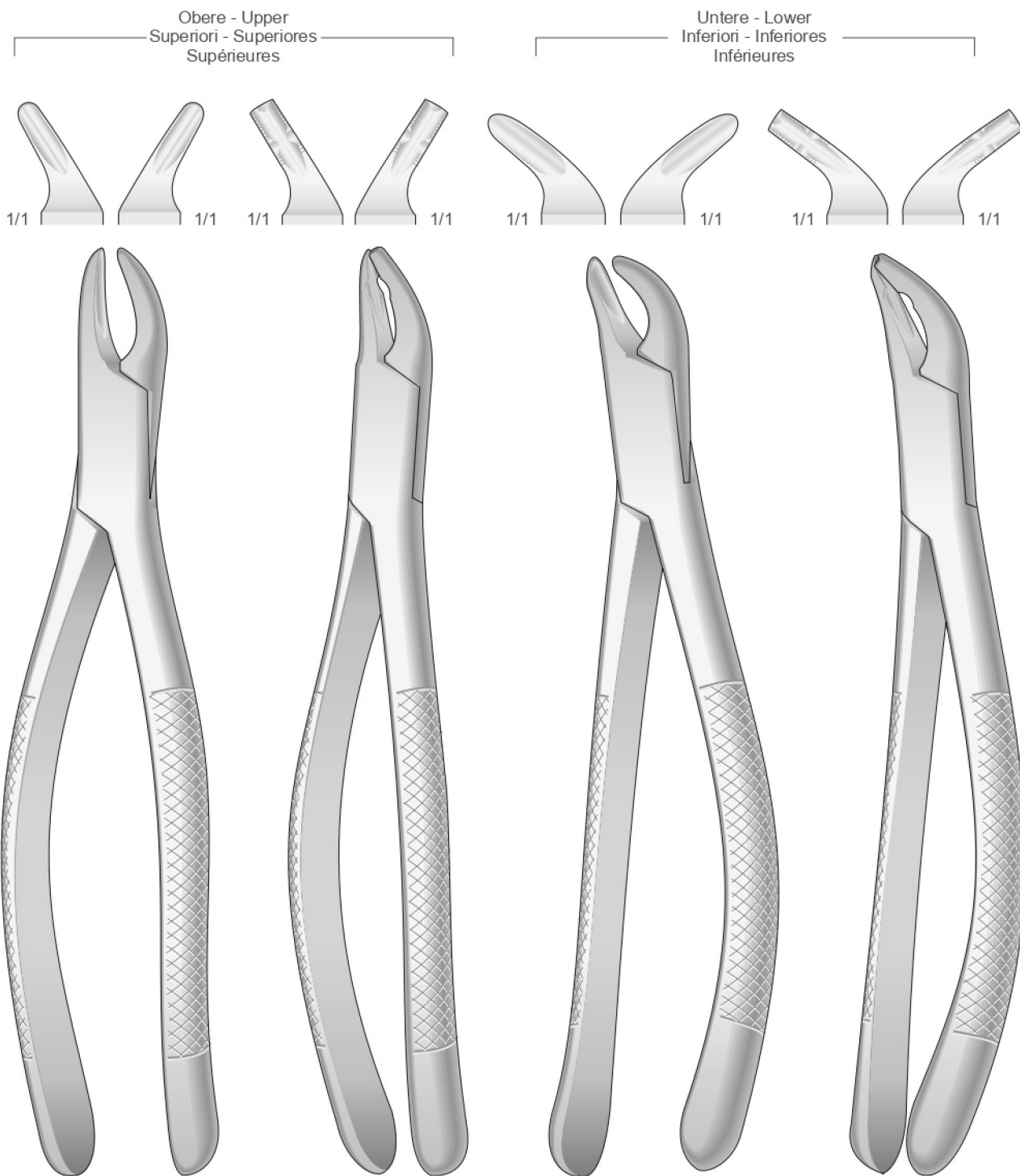

CRYER
DI-AM-150S
Fig.150 S

DI-AM-150AS
Fig.150 XAS

CRYER
DI-AM-151S
Fig.151 S

DI-AM-151AS
Fig.151 XAS

Zahnzangen, Amerikanische Form
Extracting Forceps, American Pattern
Pinze per estrazione, Forma Americana
Pinzas da extracción, Forma Americana
Daviers, Forme Américaine

Geriefte - Serrated - Striata - Estriadas - Striées

Obere Schneidezähne, Prämolaren, Wurzeln
Upper incisors, premolars, roots
Incisivi, premolari e radici superiori
Incisivos, premolares y raíces superiores
Incisives, prémolaires et racines supérieures

Untere Schneidezähne, Prämolaren, Wurzeln
Lower incisors, premolars, roots
Incisivi, premolari e radici inferiori
Incisivos, premolares y raíces inferiores
Incisives, prémolaires et racines inférieures

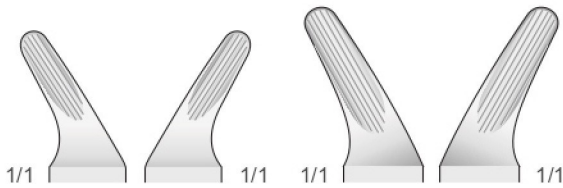

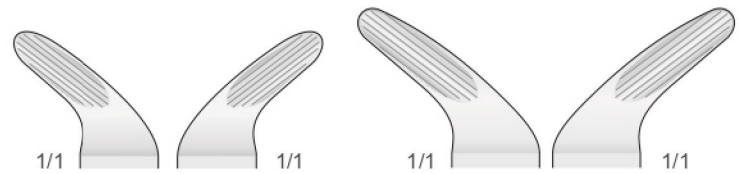

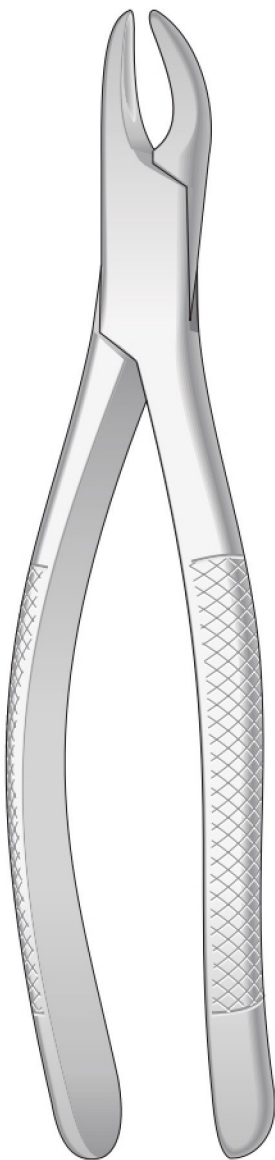

CRYER
DI-AMG-150
Fig. 150

Für Erwachsene
For adults
Per adulti
Para adultos
Pour adults

Für Kinder
For children
Per bambini
Para niños
Pour enfants

CRYER
DI-AMG-150S
Fig.150 S



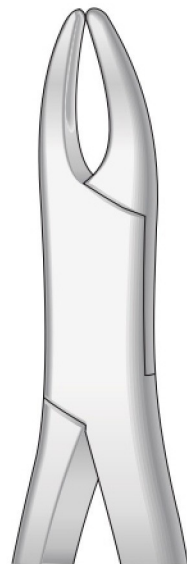

CRYER
DI-AMG-1 DI-51
Fig. 1 DI-51

Für Erwachsene
For adults
Per adulti
Para adultos
Pour adults



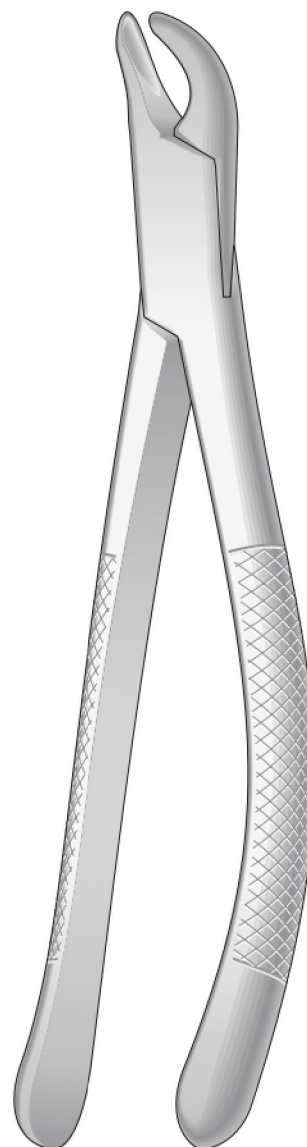

Für Kinder
For children
Per bambini
Para niños
Pour enfants

CRYER
DI-AMG-151S
Fig.151 S





Zahnzangen
Extracting Forceps
Pinze per estrazione
Pinzas da extracción
Daviers

Schneidezähne, Eckzähne, Wurzeln
Incisors, bicuspid and roots
Incisivi, canini e radici
Incisivos, caninos y raíces
Incisives, canines et racines

Molaren
Molars
Molari
Molares
Molaires



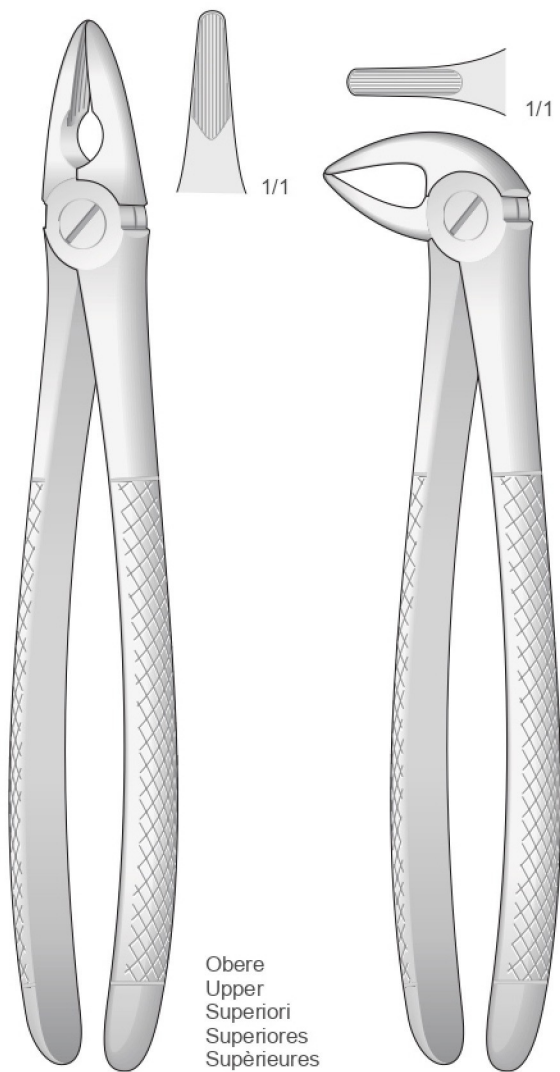

MEAD
DI-MD-1

MEAD
DI-MD-3



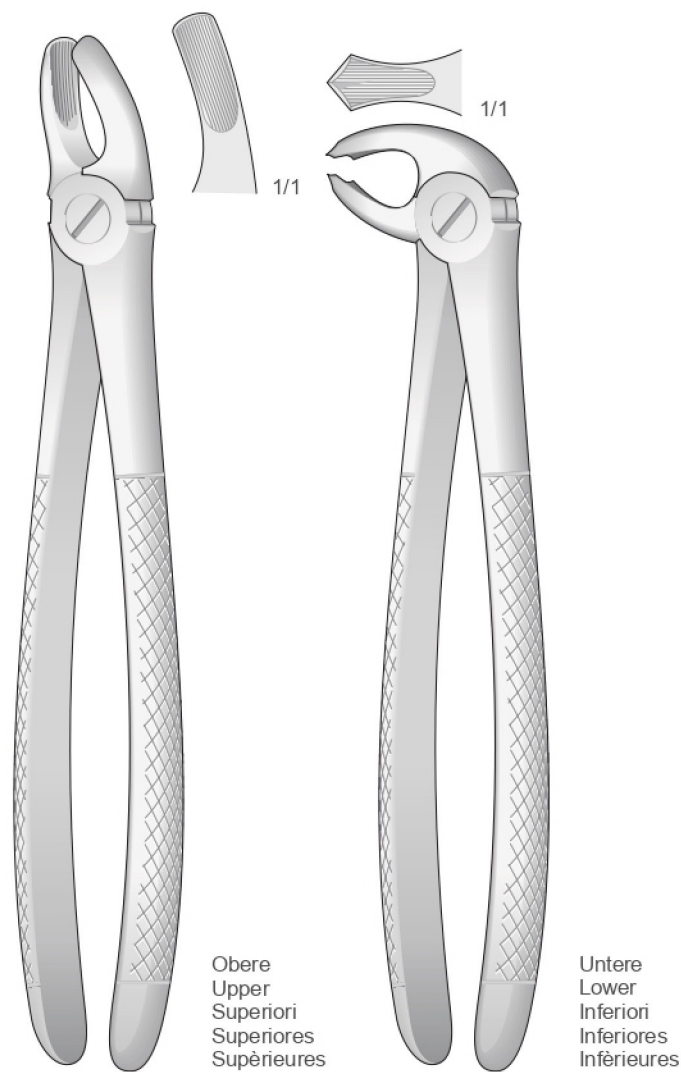

MEAD
DI-MD-2

MEAD
DI-MD-4





Kinderzahnzangen, Amerikanische Form
Extracting Forceps for children, American Pattern
Pinze per estrazione per bambini, Forma Americana
Forceps dentales para niños, Forma Americana
Daviers pour enfants, Forme Américaine

Molaren
Pedo Lower Molars
Molari
Molares
Molaires

Molaren
Pedo Lower Molars
Molari
Molares
Molaires

Zähne und wurzeln
Pedo upper incisors
Bicuspid and roots
Denti e radici
Dientes y raíces
Dentes et racines

Zähne und wurzeln
Pedo lower incisors
Bicuspid and roots
Denti e radici
Dientes y raíces
Dentes et racines



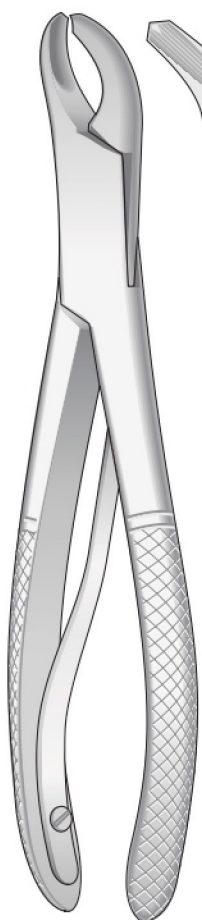

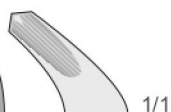

1/1



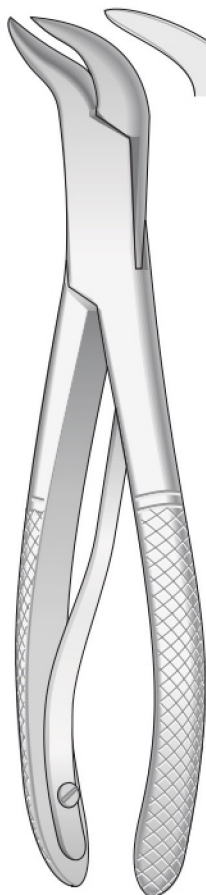

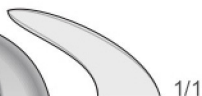

1/1



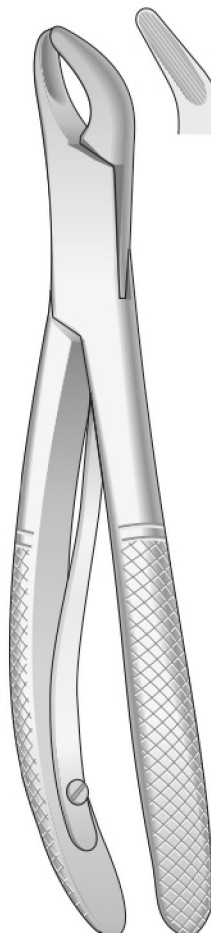

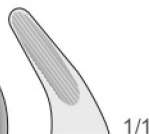

1/1



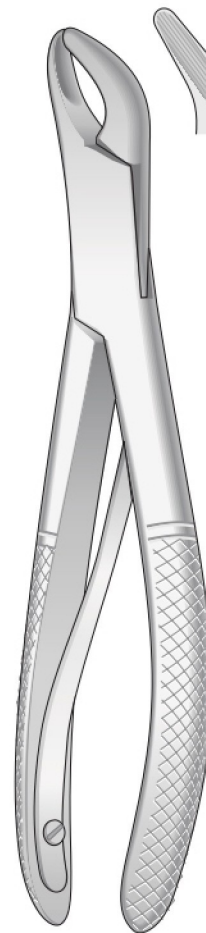

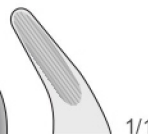

1/1

DI-PEB-175
Fig. 17SK

DI
DI-PEB-235
Fig. 23SK

DI-PEB-150S
Fig. 150SK

DI-PEB-151S
Fig. 151SK



Kinderzahnzangen
Extracting Forceps for children
Pinze per estrazione per bambini
Forceps dentales para niños
Daviers pour enfants



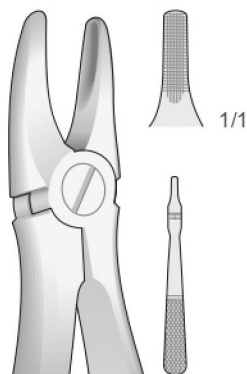

DI-PEB-1
Fig. 137

Obere Schneidezähne
Upper Incisors
Incisivi superiori
Incisivos superiores
Incisives supérieures



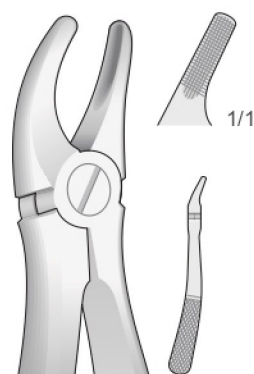

DI-PEB-2
Fig. 139

Obere Prämolaren
Upper Premolars
Premolari superiori
Premolares superiores
Prémolaires supérieures



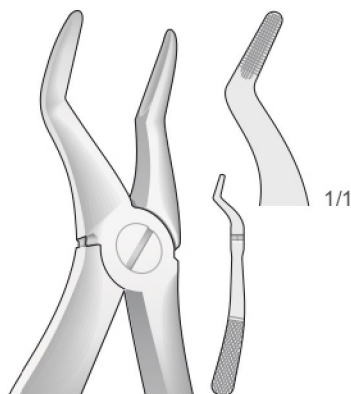

ADM-PEB-4
Fig. 51S

Obere Wurzeln
Upper roots
Radici superiori
Raíces superiores
Racines supérieures



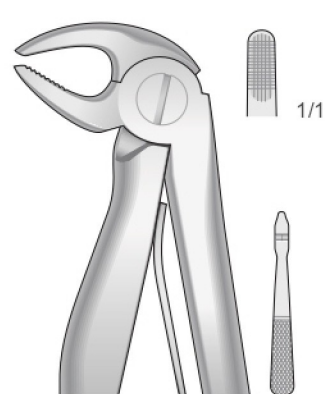

ADM-PEB-5
Fig. 5

Untere Schneidezähne
Lower incisors
Incisivi inferiori
Incisivos inferiores
Incisives inférieures



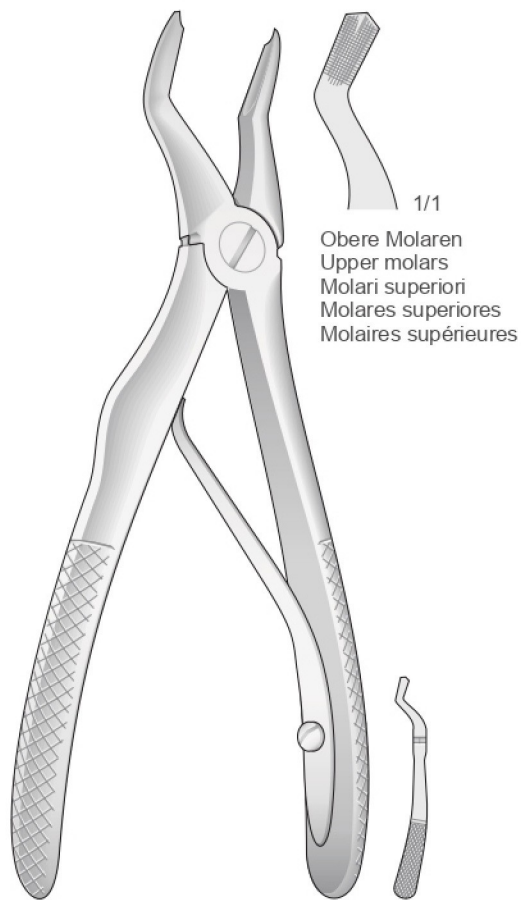

DI-PEB-3

Obere Molaren
Upper molars
Molari superiori
Molares superiores
Molaires supérieures



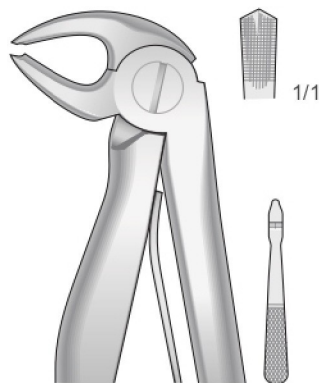

DI-PEB-6
Fig. 6

Untere Molaren
Lower Molars
Molari inferiori
Molares inferiores
Molaires inférieures

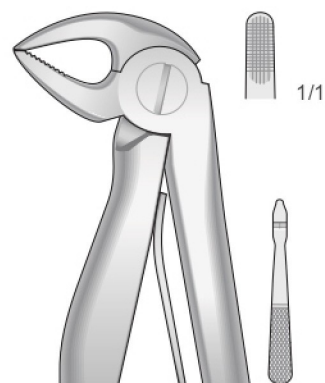

DI-PEB-7
Fig. 7

Untere Wurzeln
Lower roots
Radici inferiori
Raíces inferiores
Racines inférieures



Zahnzangen
Extracting Forceps
Pinze per estrazione
Pinzas da extracción
Daviers



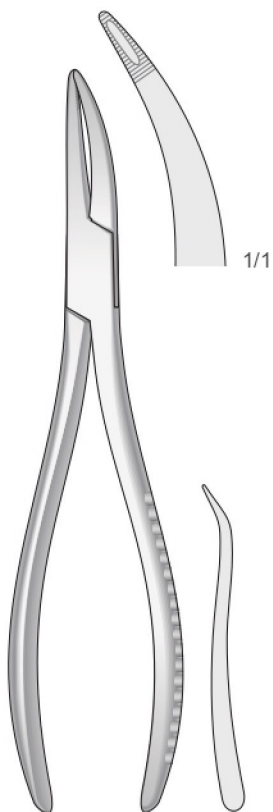

Obere Wurzeln, Universal
Upper roots, Universal
Radici superiori, Universale
Raices superiores, Universal
Racines superieures, Universel

WITZEL
DI-DK-26
170 mm



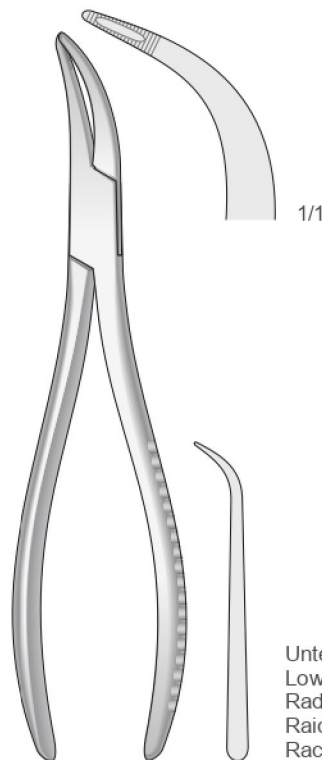

Untere Wurzeln, Universal
Lower roots, Universal
Radici inferiori, Universale
Raices inferiores, Universal
Racines inferieures, Universel

WITZEL
DI-DK-28
165 mm



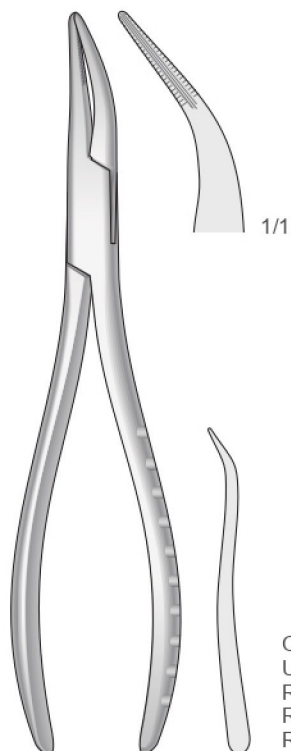

Obere Wurzeln, Universal
Upper roots, Universal
Radici superiori, Universale
Raices superiores, Universal
Racines superieures, Universel

DI-400 (300)
165 mm

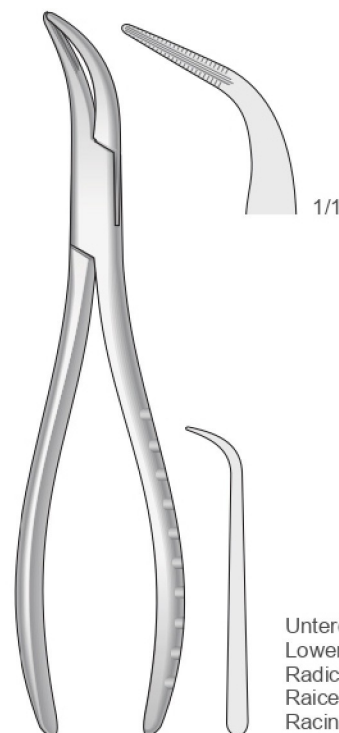

Untere Wurzeln, Universal
Lower roots, Universal
Radici inferiori, Universale
Raices inferiores, Universal
Racines inferieures, Universel

DI-401 (301)
165 mm





Wurzelfragmentinstrumente
Root Fragment Forceps
Strumenti per frammenti di radici
Instrumentos para fragmentos de raíces
Instruments pour fragments de racines



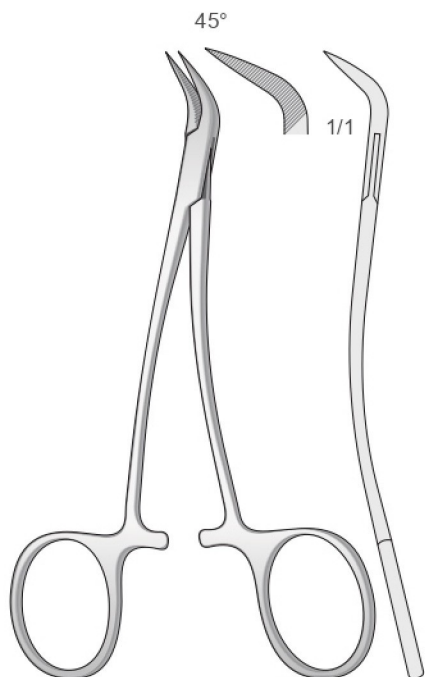

PEET
DI-DR-40
120 mm

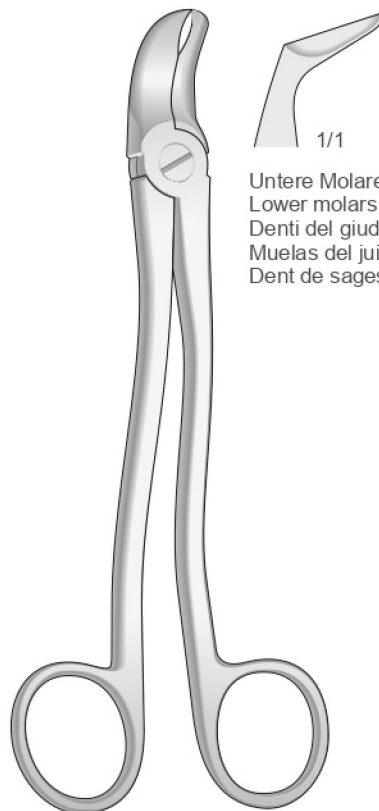

DI-RO-1
175 mm

1/1

Untere Molaren und Weisheitszähne
Lower molars and wisdom teeth
Denti del giudizio e molari inferiori
Muelas del juicio y molares inferiores
Dent de sagesse et molaires inférieures

Wurzelfragmente
Root fragments
Frammenti di radici
Fragmentos de raíces
Fragments de racines



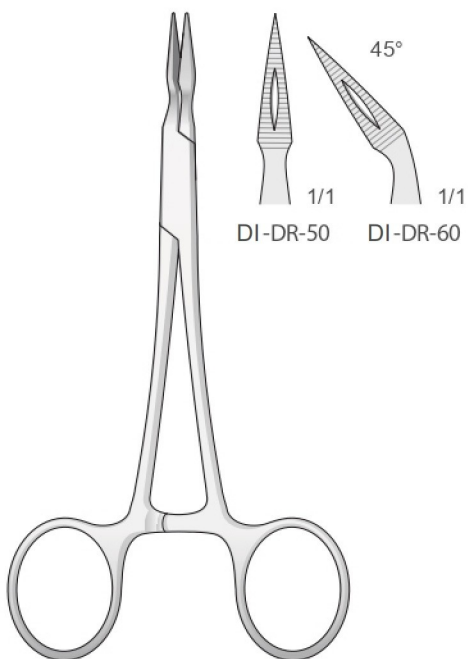

STIEGLITZ
DI-DR-50/ DI-DR-60
140 mm



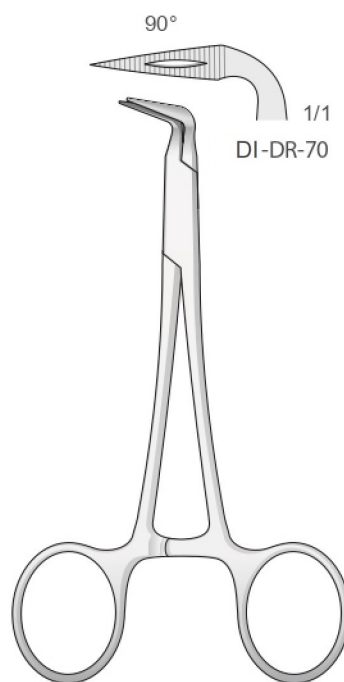

STIEGLITZ
DI-DR-70
120 mm

90°

DI-DR-70



Wurzelfragmentinstrumente
Root Fragment Forceps
Strumenti per frammenti di radici
Instrumentos para fragmentos de raíces
Instruments pour fragments de racines



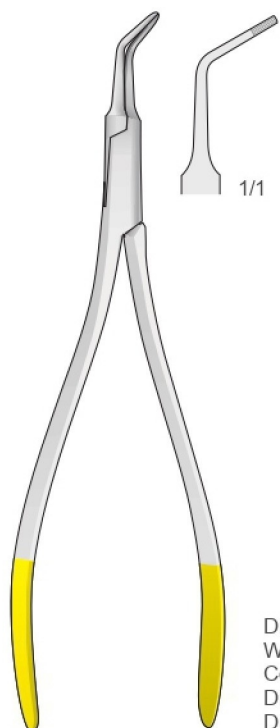

Diamantiert
With Diamond
Con diamante
Diamantada
Diamantées

DI-DA-01M
130 mm

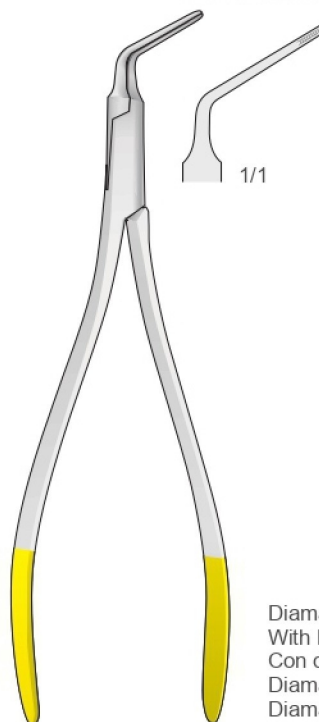

Diamantiert
With Diamond
Con diamante
Diamantada
Diamantées

DI-DA-10
130 mm



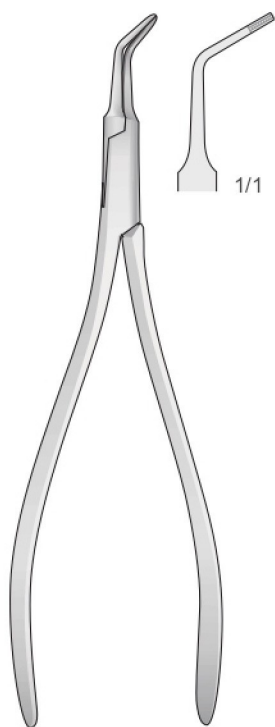

DI-DA-01
130 mm



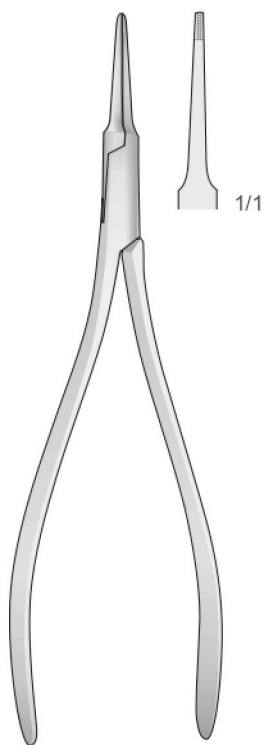

DI-DA-02
130 mm



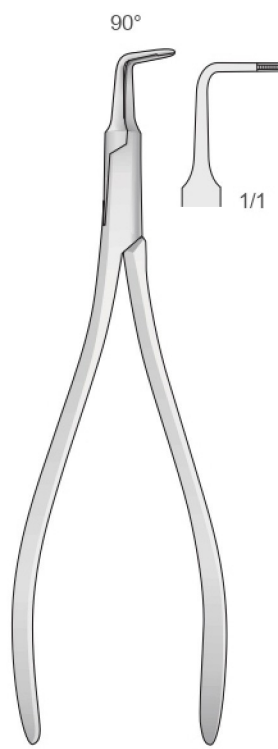

DI-DA-03
125 mm